

The Masticatory Muscles of the Naked Mole-Rat, *Heterocephalus glaber* (Mammalia, Rodentia)

The naked mole-rat, *Heterocephalus glaber*, of the family Bathyergidae is a subterranean rodent that digs extensive tunnel systems with its incisors. It has been the subject of considerable research in recent years owing to its many highly specialised adaptations. As well as being one of only two eusocial species of mammal, the naked mole-rat is also extremely long-lived, **insensitive to acid-induced pain, and almost totally resistant to cancer**. Yet, much of the basic anatomy of this species remains undocumented. In this paper, we describe the morphology of the jaw-closing musculature of the naked mole-rat, as revealed by contrast-enhanced micro-computed tomography. This technique uses an iodine stain to enable the imaging of soft tissues with microCT. The iodine-enhanced scans were used to create 3D reconstructions of the naked mole-rat masticatory muscles from which muscle masses were calculated. The jaw-closing musculature of *Heterocephalus glaber* is ~~relatively~~ very large compared to other rodents and is dominated by the superficial masseter, the deep masseter and the temporalis. The temporalis in particular is very large for a rodent, covering the entirety of the braincase and much of the rear part of the orbit. The morphology of the superficial and deep masseters described here differs from two other published descriptions of bathyergid masticatory muscles, but is more similar to the arrangement seen in other rodent families. The zygomaticomandibularis (ZM) muscle does not protrude through the infraorbital foramen on to the rostrum and thus the naked mole-rat would generally be considered protrogomorphous rather than hystricomorphous, ~~although it probably evolved from a hystricomorphous ancestor and secondarily lost the rostral portion of the ZM~~. Overall, the morphology of the masticatory musculature indicates a species with a powerful bite force and a wide gape – both important adaptations for a life dominated by digging with the incisors.

1 **Authors: Philip G. Cox¹ and Chris G. Faulkes²**

2 *¹Hull York Medical School, University of Hull, Cottingham Road, Hull, HU6 7RX, UK*

3 *²School of Biological and Chemical Sciences, Queen Mary University of London, Mile End Road,*

4 *London E1 4NS, UK*

5 **Corresponding author: Philip G. Cox**


6 **Address:** Centre for Anatomical and Human Sciences, Hull York Medical School, University of

7 Hull, Cottingham Road, Hull, HU6 7RX, UK

8 **Telephone:** 01904 321744

9 **Email:** philip.cox@hyms.ac.uk

10 Introduction

11 The African mole-rats, or blesmols, (family Bathyergidae) are a highly specialised group of
12 subterranean rodents. According to recent estimates (Faulkes & Bennett, 2013), the family
13 comprises thirty or more species, in six genera, and is inferred to have originated in the Eocene of
14 Africa (Huchon & Douzery, 2001) although the earliest known fossils are Miocene in age
15 (Faulkes *et al.*, 2004). On the basis of lower jaw and inner ear morphology, the bathyergids were
16 considered members of the Hystricognathi by Tullberg (1899). Subsequent works tended to
17 preserve this relationship, with the Bathyergidae frequently being closely allied to two other
18 families of Old World hystricognaths, the Thryonomyidae and Petromuridae (Landry, 1957;
19 Wood, 1974). However, a degree of doubt remained over the placement of bathyergids owing to
20 the unusual morphology of their masticatory muscles. Almost all living rodents can be classified
21 as sciuriform (squirrel-like), myomorph (mouse-like) or hystricomorph (porcupine-like) based
22 on the morphology of the masseter muscle (Brandt, 1855; Wood, 1965). Most members of the
23 Hystricognathi are defined as being hystricomorph, owing to the possession of an enlarged
24 infraorbital foramen, through which a substantial portion of the zygomaticomandibularis (ZM)
25 muscle (or medial masseter) extends to take an origin on the rostrum. However, in the
26 Bathyergidae, the infraorbital foramen is small, simply transmitting the infraorbital artery and the
27 infraorbital branch of the maxillary nerve (Maier & Schrenk, 1987) as in most other mammals,
28 and no part of the masticatory musculature attaches to the rostrum. This morphology is termed
29 protrogomorphous, and is the ancestral condition for rodents seen in many Eocene fossil taxa
30 (Wood, 1965) and the extant mountain beaver, *A.  montia rufa* (Druzinsky, 2010). It should be
31 noted, however, that a moderate enlargement of the infraorbital foramen is seen in two recently-
32 split extant genera of blesmols, *Cryptomys* (Boller, 1970; Morlock, 1983) and *Fukomys* (Van
33 Daele, *et al.*, 2009), as well as in genera from the Miocene of East Africa, (Lavocat, 1973, 1974).
34 In *Cryptomys* and *Fukomys* this enlargement is accompanied by a very limited extension of the
35 ZM through the foramen on to the rostrum (Boller, 1970; Van Daele *et al.*, 2009).

36 Bathyergid protrogomorphy was the subject of some debate for a number of years, particularly
37 with regard to its evolutionary history: Does the bathyergid condition represent retention of the
38 primitive condition or is the morphology secondarily derived? Tullberg (1899) and Wood (1965,
39 1985) believed that bathyergids show the ancestral condition, and that *Cryptomys* demonstrates
40 nascent hystricomorphy. On the other hand, Landry (1957), Lavocat (1974) and Luckett &

41 Hartenberger (1985) were of the opinion that bathyergids evolved from a hystricomorph ancestor,
42 and that their current morphology represents a reversal to the primitive condition. Maier &
43 Schrenk (1987) added support to the latter view by showing that small bundles of fibres of the
44 ZM muscle protrude through the infraorbital foramen early in development in two genera of
45 blesmols, *Bathyergus* and *Georychus*, but subsequently retreat from the rostrum, and are absent at
46 birth. More recently, molecular analyses have supported a close evolutionary association of the
47 Bathyergidae, Thryonomyidae (cane-rats) and Petromuridae (dassie rat), termed the Phiomorpha,
48 within the Hystricognathi (Blanga-Kanfi *et al.*, 2009; Fabre *et al.*, 2012). Given the clear
49 hystricomorphy of *Thryonomys* and *Petromus* (Woods, 1972), it is more parsimonious to assume
50 that blesmols have evolved from a hystricomorph ancestor, than that they have retained the
51 protrogomorph condition, and that hystricomorphy has evolved at least three times independently
52 within the hystricognath radiation.

53 Despite the controversy surrounding mole-rat muscular morphology, there very few detailed
54 descriptions of the masticatory musculature of bathyergids. In his monumental study of rodent
55 anatomy, Tullberg (1899) included three bathyergid species: *Georychus capensis*, *Georychus*
56 *coecutiens* (now synonymised with *Cryptomys hottentotus* according to Wilson & Reeder [2005])
57 and *Bathyergus maritinus* (now *B. suillus*). As mentioned above, the jaw-closing muscles of
58 *Cryptomys hottentotus* were also described by Boller (1970). Mook (1983) examined all five
59 genera of bathyergids recognised at the time (*Bathyergus*, *Cryptomys*, *Georychus*, *Heliophobius*
60 and *Heterocephalus*), but only provided detailed descriptions of the musculature of *Cryptomys*.
61 More recently, the jaw-closing muscles of the genus *Fukomys* (formerly part of *Cryptomys* [Kock
62 *et al.*, 2006]) were briefly described by Van Daele *et al.* (2009). The Bathyergidae were excluded
63 from the comparative study of New and Old World hystricomorphs of Woods (1972) owing to
64 their perceived protrogomorphy. This study aims to fill at least part of this gap in the comparative
65 literature by examining the masticatory musculature of one particularly notable absentee, the
66 naked mole-rat.


67 The naked mole-rat, *Heterocephalus glaber* (Rüppell, 1842), is found in the hot, dry regions of
68 the Horn of Africa (Honeycutt *et al.* 1991), and is probably the most well-known bathyergid
69 species. It is completely subterranean, and as its name suggests is almost totally hairless (Jarvis
70 and Bennett, 1991). Like all bathyergids except *Bathyergus*, it digs with its incisors and is able to
71 close its lip folds behind the incisors to prevent soil from entering the mouth during tunnelling

72 (Tucker, 1981). The naked mole-rat is the only species within the genus *Heterocephalus*, and
73 phylogenetic analyses indicate that it is the most basal species of the family (Allard & Honeycutt,
74 1992), with an estimated divergence from the other bathyergid genera between 40 and 48 million
75 years ago (Faulkes *et al.*, 2004), or 33-35 million years ago, depending on the fossil calibration of
76 the molecular clock (Faulkes *et al.*, 2011; Ingram *et al.*, 2004). On this basis, some authors place
77 the naked mole-rat in its own subfamily, the Heterocephalinae, distinct from the remaining genera
78 in the Bathyerginae (e.g. Wilson & Reeder, 2005). The naked mole-rat first came to prominence
79 scientifically when it was shown that its complex social structure is in fact a rare example of
80 eusociality in vertebrates (Jarvis, 1981, 1991). That is, naked mole-rats have a caste system
81 equivalent to that of ants and termites, with a breeding female, or queen, at the top of the
82 hierarchy, and smaller, non-breeding workers at the bottom. Since then, naked mole-rats have
83 been discovered to possess many other unusual qualities that have placed them in the forefront of
84 research in a number of fields. For example, naked mole-rats appear to be insensitive to acid-
85 induced pain (Smith *et al.*, 2011), extraordinarily resistant to cancer (Seluanov *et al.*, 2009), and
86 extremely long-lived for a small rodent (Buffenstein, 2005).

87 Notwithstanding the many unique adaptations of the naked mole-rat, much of its basic anatomy
88 remains underexplored. This may be in part because the small size of this species renders traditional
89 dissection very difficult. However, the small size also makes the naked mole-rat an ideal
90 candidate for digital dissection via contrast-enhanced micro-computed tomography (microCT)
91 and virtual reconstruction. This technique is based on the work of Metscher (2009) and Jeffery *et*
92 *al.* (2011) and involves the staining of biological specimens with iodine potassium iodide (I₂KI)
93 to enable the visualisation of soft tissues with microCT. The musculature of several rodent
94 species has already been successfully imaged using this technique (Cox & Jeffery, 2011; Hautier
95 *et al.*, 2012; Baverstock *et al.*, 2013) as well as that of other vertebrates (Tsai & Holliday, 2011;
96 Düring *et al.*, 2013; George & Holliday, 2013; Gignac & Kley, 2014; Lautenschlager *et al.*,
97 2014). The aim of this study is to provide a complete description of the jaw-closing musculature
98 of *Heterocephalus glaber*. This will enable comparisons to be made between the naked mole-rat
99 and the other genera of bathyergids already described in the literature. Given the basal position of
100 the naked mole-rat amongst the extant genera, the morphology of the masticatory muscle in this
101 species is a vital piece of evidence in determining whether protrogomorphy is ancestral or
102 secondarily-derived in the Bathyergidae.

103 **Materials and Methods**

104 *Sample and scanning*

105 Three naked mole-rat (*Heterocephalus glaber*) individuals were obtained from the collections
106 held by CGF at Queen Mary University of London. The specimens were all non-breeding
107 work  and had been preserved in 95% ethanol for several years. In order to visualise the bony
108 morphology, the specimens were imaged using microCT at the Department of Engineering,
109 University of Hull. Isometric voxel sizes ranged between 0.015 and 0.02 mm. Following the
110 initial scanning, the specimens were immersed in a 5% solution of I₂KI dissolved in phosphate-
111 buffered formal saline for a period of two weeks. The stained specimens were then microCT
112 scanned, again at the Department of Engineering, University of Hull. The scan was performed at
113 80 kV and 60 μA without a filter, with 4000 projections averaging 2 frames per projection, and
114 using a beryllium target. Voxels were isometric and ranged between 0.022 and 0.024 mm in size.

115 *Digital reconstruction*

116 Only one of the contrast-enhanced microCT scans (corresponding to specimen ‘Hetero3’) was
117 sufficiently well-resolved to enable virtual reconstruction of the masticatory muscles. This scan
118 was imported as a stacked TIFF into Avizo 8.0 (FEI Visualization Sciences Group, Burlington,
119 MA, USA), and the masticatory muscles of the right side of the head were reconstructed.
120 Although the muscles were clearly visible as individual components, the contrast difference
121 between muscle and bone was not sufficiently different to enable automatic thresholding of the
122 muscles. Thus manual segmentation was employed to produce the 3D muscle reconstructions.
123 The cranium and mandible were also reconstructed to facilitate the visualisation of attachment
124 areas. However, the bony components were reconstructed from the initial unstained scans to
125 allow automatic thresholding. Bone and muscle reconstructions were then brought together and
126 aligned in Avizo 8.0 to produce high resolution figures and movies. Downsampled surface files of
127 the skull, mandible and muscles were combined using Adobe 3D Reviewer (Adobe Systems Inc.,
128 San Jose, CA, USA) to produce a 3D interactive PDF (Supplementary File S1) following the
129 method outlined by Lautenschlager (2014). Muscle volumes were calculated by Avizo 8.0 and
130 converted to masses assuming muscle density of 1.0564 g/cm³ (Murphy & Beardsley, 1974). It
131 was clear from the microCT images that the specimen had suffered extensive soft tissue
132 shrinkage. This is likely to be a result of the iodine staining (Vickerton *et al.*, 2013) as well as the
133 lengthy preservation time. Therefore the absolute mass of each masticatory muscle should be

134 approached with some caution. However, the preservation and staining techniques affect all
135 muscles equally, so the relative proportions of the muscles can be analysed with confidence.
136 Condylbasal cranial length (distance from prosthion to basion) of the specimen was measured as
137 a proxy for size.

138 The arrangement of jaw-closing muscles in the naked mole-rat revealed by contrast-enhanced
139 microCT was compared to previously published descriptions of masticatory muscles in other
140 bathyergids: Tullberg (1899); Boller (1970); Morlock (1983) and Van Daele *et al.* (2009). In
141 addition, to understand how naked mole-rat masticatory muscles relate to rodents more generally,
142 the results here were compared to published descriptions of other rodents including
143 sciuriforms, myomorphs and hystricomorphs, as well as the only living protrogomorph,
144 *Aplodontia rufa*. The literature consulted was as follows: Müller, 1933 (*Hydrochaerus*); Greene,
145 1935 (*Rattus*); Schumacher & Rehmer, 1962 (*Cavia, Rattus*); Wood, 1965 (*Marmota, Myocastor,*
146 *Ondatra*); Turnbull, 1970 (*Sciurus, Rattus, Hystrix*); Woods, 1972 (*Proechimys, Echimys,*
147 *Isothrix, Mesomys, Myocastor, Octodon, Ctenomys, Erethizon, Cavia, Chinchilla, Dasyprocta,*
148 *Thryonomys, Petromus*); Weijs, 1973 (*Rattus*); Woods & Howland, 1979 (*Capromys,*
149 *Geocapromys, Plagiodontia, Myocastor*); Woods & Hermanson, 1985 (*Capromys, Geocapromys,*
150 *Plagiodontia, Myocastor, Echimys, Octodon, Erethizon, Coendou, Dasyprocta, Atherurus,*
151 *Thryonomys, Petromus*); Offermans & De Vree, 1989 (*Pedetes*); Ball & Roth, 1995 (*Sciurus,*
152 *Microsciurus, Sciurillus, Tamiasciurus, Tamias, Glaucomys*); Thorington & Darrow, 1996
153 (*Aplodontia, Paraxerus, Funisciurus, Myosciurus, Heliosciurus, Protoxerus, Funambulus,*
154 *Calliosciurus, Tamiops, Xerus, Atlantoxerus, Ratufa*); Olivares *et al.*, 2004 (*Aconaemys,*
155 *Octomys, Tympanoctomys, Spalacopus, Octodon, Octodontomys*); Satoh & Iwaku, 2004
156 (*Cricetulus, Mesocricetus, Phodopus, Tscherkia*); Satoh & Iwaku, 2006 (*Onychomys*); Satoh &
157 Iwaku, 2009 (*Neotoma, Peromyscus*); Druzinsky, 2010 (*Aplodontia, Cynomys, Tamias,*
158 *Marmota, Ratufa, Sciurus, Thomomys*); Hautier & Saksiri, 2009 (*Laonastes*); Hautier, 2010
159 (*Ctenodactylus*); Cox & Jeffery, 2011 (*Cavia, Rattus, Sciurus*); Baverstock *et al.*, 2013 (*Mus*).

160 Results

161 The cranial length of the scanned specimen of *Heterocephalus glaber* was 18.9 mm. The absolute
162 masses and relative proportions of the jaw-closing muscles are given in Table 1. Although the
163 absolute muscle masses are of limited use, given the extensive muscle shrinkage that has taken

164 place, it should be noted that the total muscle masticatory mass (0.242 g) is 75% of that reported
165 for the rat (Cox & Jeffery, 2011), despite the naked mole-rat skull being under half the length of
166 the rat skull. Thus, even before muscle shrinkage has been accounted for, the naked mole-rat
167 clearly has very large jaw-closing muscles compared to other rodents. The muscles of mastication
168 are described below and shown in Figs. 1-5. A 3D interactive reconstruction is provided in the
169 supplementary PDF (Supplementary File S1) and a rotating reconstruction is given in the
170 supplementary movie (Supplementary File S2).

171 *Superficial masseter*

172 The superficial masseter is a moderately large muscle in the naked mole-rat, forming just under a
173 quarter of the masticatory muscle mass (Table 1). It takes a small tendinous origin from the
174 ventral surface of the anterior zygomatic arch where it meets the skull. From its origin, the
175 superficial masseter runs postero-ventrally along the anterior border of the deep masseter, and
176 inserts along the ventral margin of the mandible. It also wraps around the mandibular margin and
177 extends over the medial mandibular surface. This section of the superficial masseter, known as
178 the *pars reflexa* (Turnbull, 1970), pushes backwards, around the insertion of the medial
179 pterygoid, almost reaching the posteriormost tip of the medial surface of the angle (Figs. 2 and 3).

180 The microCT images of the naked mole-rat do not indicate that the superficial masseter is
181 separated into smaller divisions. In most other descriptions of hystricomorph rodents, the
182 superficial masseter is either divided into a *pars horizontalis* and a *pars reflexa* (e.g. Turnbull,
183 1970), or into a main section and a small *pars anterior* that originates from the mesial edge of the
184 tendon (e.g. Woods, 1972; Woods & Hermanson, 1985; Hautier & Saksiri, 2009; Hautier, 2010).
185 No *pars anterior* was identified in the naked mole-rat, but an extensive *pars reflexa* was clearly
186 visible. Two previous descriptions of bathyergid musculature have reported a superficial masseter
187 morphology not found in any other rodent species. Boller (1970) described a large superficial
188 masseter in *Cryptomys* that completely covered the deep masseter in lateral view. He divided this
189 muscle into three parts, termed M2, M1a and M1b, the latter being essentially synonymous with
190 the superficial masseter described here. This configuration was also reported for *Fukomys* by Van
191 Daele *et al.* (2009), although the authors note that the separation between the superficial masseter
192 and deep masseter is very difficult. In this study, no part M1a or M2 could be identified, with all
193 musculature dorsal to the superficial masseter being assigned to the deep masseter – a view
194 shared by Morlock (1983).

195 *Deep masseter*

196 The deep masseter is very similar in size to the superficial, forming 25% of the total muscle mass
197 (Table 1). It lies immediately dorsal to the superficial masseter, originating along the length of the
198 ventral border of the zygomatic arch and inserting on the masseteric ridge on the ventral part of
199 the mandibular ramus (Fig. 4). As mentioned above, the deep masseter is not covered by part M2
200 of the superficial masseter as described by Boller (1970) and Van Daele *et al.* (2009), but is
201 clearly visible in lateral view (as noted by Morlock, 1983). Thus, the naked mole-rat has a
202 morphology similar to that seen in many hystricomorph taxa, such as *Proechimys* (Woods, 1972),
203 *Myocastor* (Woods & Howlands, 1979) and *Plagiodontia* (Woods & Hermanson, 1985). In some
204 rodents, particularly sciuriforms and myomorphs, the deep masseter has often been split into
205 anterior and posterior portions (e.g. Greene, 1935; Weijs, 1973; Ball & Roth, 1995; Thorington &
206 Darrow, 1996; Cox & Jeffery, 2011), but, in common with many descriptions of
207 hystricomorphous rodents (e.g. Müller, 1933; Offermans & De Vree, 1989; Woods, 1972; Woods
208 & Hermanson, 1985), no division of the deep masseter was found in *Heterocephalus glaber*.

209 *Zygomaticomandibularis*

210 The ZM is the deepest of the three muscle layers running from the zygomatic arch to the
211 mandible. In the naked mole-rat, as in *Fukomys* (Van Daele *et al.*, 2009) it is clearly separable
212 from the deep masseter that lies immediately lateral to it. The iodine-enhanced microCT images
213 in this study show three distinct portions of the ZM (Fig. 5): a posterior ZM originating from the
214 glenoid fossa and running antero-ventrally to insert on the middle of the lateral mandibular
215 ramus; an anterior ZM with an origin spanning the jugo-squamosal suture on the medial surface
216 of the zygomatic arch, and an insertion on the ventral part of the coronoid process; and an
217 infraorbital ZM that originates from the anteriormost part of the orbit where the zygomatic arch
218 meets the skull and the small infraorbital foramen pierces the maxilla, and inserts at the base of
219 the coronoid process lateral to the distal molar. No part of the infraorbital ZM was seen to pass
220 through the infraorbital foramen, but this muscle was so named as it appears to be homologous
221 with the infraorbital ZM in other rodents (e.g. Weijs, 1973; Olivares *et al.*, 2004; Satoh & Iwaku,
222 2006, 2009; Cox & Jeffery, 2011).

223 The above description of the ZM largely matches that of Tullberg (1899) and Morlock (1983),
224 differing only in nomenclature. Tullberg (1899) clearly identifies three portions of the medial

225 masseter (equivalent to the ZM here), but assigns the rostral two portions to the ‘*Portio anterior*
226 *masseteris medialis*’ rather than splitting them into infraorbital and anterior sections. Morlock
227 (1983) identifies the three parts as (caudal to rostral): posterior ZM, anterior ZM and ‘*maxillo-*
228 *mandibularis*’. There are, however, substantial differences in the muscle arrangement described
229 by Boller (1970) in *Cryptomys*. The middle part, here identified as the anterior ZM, was
230 determined by Boller (1970) to be a ventral extension of the temporalis muscle (*pars zygomatica*)
231 on to the lateral surface of the mandible. This was not thought to be the case in the naked mole-
232 rat specimen scanned for this study as, in common with Morlock (1983) no clear connection
233 between this muscle and the temporalis could be seen.

234 *Temporalis*

235 The temporalis is the largest jaw-closing muscle in *Heterocephalus glaber*, forming around 32%
236 of the masticatory muscle mass (Table 1). Its origin covers the entire parietal bone and much of
237 the frontal and squamosal as well, extending from the dorsal midline down to the zygomatic
238 process of the squamosal, and from the occipital bone across the braincase well into the orbit
239 (Fig. 5). The insertion is on the tip and widely across the medial surface of the coronoid process.
240 Amongst the rodents, only the rat has been reported to possess a temporalis comprising over 30%
241 of the masticatory musculature (Turnbull, 1970). Most of the closer relatives of the blind mole-rats
242 the Hystricognathi have much smaller temporal muscles comprising between 5% and 15% of
243 masticatory muscle mass (Müller, 1933; Turnbull, 1970; Cox & Jeffery, 2011).

244 *Medial pterygoid*

245 The medial pterygoid is split into two branches at its origin – a small branch that attaches to the
246 lateral surface of the pterygoid plate, and a much larger branch that originates deep within the
247 pterygoid fossa. The fossa opens into the braincase in *Heterocephalus glaber* as it does in all
248 bathyergids and all hystricognaths except *Hydrochoerus* (Woods, 1972). The two branches of the
249 medial pterygoid unite and run caudally, ventrally and laterally to take a long, narrow insertion on
250 the medial surface of the angle of the mandible (Fig. 3). As mentioned above the insertion of the
251 medial pterygoid is almost completely surrounded by the *pars reflexa* of the superficial masseter
252 (Figs. 2 and 3).

253 Compared to many other rodents such as *Sciurus* (Turnbull, 1970; Ball & Roth, 1995; Cox &
254 Jeffery, 2011) and *Cavia* (Schumacher & Rehmer, 1962; Cox & Jeffery, 2011), the medial

255 pterygoid is a relatively small component of the naked mole-rat masticatory system, forming just
256 6% of the muscle mass (Table 1). However, it is comparable to the size of the medial pterygoid
257 measured in *Cryptomys* (Boller, 1970) and *Rattus* (Schumacher & Rehmer, 1962; Cox & Jeffery,
258 2011).

259 *Lateral pterygoid*


260 The lateral pterygoid originates from the lateral pterygoid plate and part of the alisphenoid bone,
261 dorsal to the smaller branch of the medial pterygoid. From its origin it extends postero-laterally,
262 in an almost horizontal plane, to the medial surface of the mandibular condyle (Fig. 3). The
263 insertion is immediately dorsal to the *pars reflexa* of the superficial masseter. The muscle forms
264 around 2% of the masticatory musculature (Table 1), somewhat less than many other rodents (e.g.
265 Turnbull, 1970; Ball & Roth, 1995; Cox & Jeffery, 2011; Baverstock, 2013).

266 **Discussion**

267 ~~The naked mole-rat, *Heterocephalus glaber*, is a particularly fascinating and unusual mammal,
268 even within its own family, the Bathyergidae. It has been the subject of a great deal of scientific
269 enquiry regarding its social structure (Jarvis, 1981), cancer resistance (Seluanov *et al.*, 2009),
270 pain insensitivity (Smith *et al.*, 2011), and longevity (Buffenstein, 2005). Despite the large
271 amount of research devoted to this species, little has been published on its anatomy. Here, the
272 technique of iodine enhanced microCT scanning (Metscher, 2009; Jeffery *et al.*, 2011) was used
273 to visualise the jaw closing musculature of the naked mole-rat. Although the specimen studied
274 had been preserved for several years in ethanol and undergone a substantial amount of muscle
275 shrinkage, the iodine potassium iodide staining was very successful in revealing the different
276 layers and sections of the masticatory muscles.~~

277 The masticatory system of the naked mole-rat is relatively very large compared to other rodents
278 (Cox & Jeffery, 2011). In fact, Jarvis & Sherman (2002) report that the jaw muscles constitute
279 around a quarter of the entire muscle mass of the naked mole-rat. The masticatory complex is
280 dominated by three muscles: the superficial masseter, the deep masseter and the temporalis. The
281 superficial and deep masseters form together almost 50% of the masticatory musculature.
282 Gorniak (1977) and Byrd (1981) suggested that these muscles have an important role in the
283 closing and power strokes of biting at both the incisors and molars. Thus, the large masseter in

284 the naked mole-rat is likely to deliver a large bite force. In addition, the strong horizontal
285 component of pull in the superficial masseter is likely to make this muscle the main protractor of
286 the lower jaw, as proposed by Hiiemae (1971). The microCT images revealed a large portion of
287 the superficial masseter that wraps around the ventral margin of the mandible and inserts on the
288 medial surface of the ramus, known as the *pars reflexa*. Various functions have been suggested
289 for this part of the muscle, including fine control of jaw opening (Weijjs & Dantuma, 1975) and
290 increase in the resting length of the muscle to facilitate wider gapes (Sato & Iwaku, 2004).

291 The relative size of the temporalis muscle in the naked mole-rat (32% of masticatory muscle
292 mass) is one of the largest seen in rodents. In particular, the temporalis is very large compared to
293 other species in the Hystricognathi, extending across the entire temporal region of the cranium
294 and also pushing into the orbit. The highly reduced size of the eye in the naked mole-rat may
295 have partly facilitated the increase in size of the temporalis, enabling its anterior expansion into
296 the relatively unoccupied orbit (Lavocat, 1973). Such a large temporalis is likely to be acting as a
297 powerful elevator of the jaw (Hiiemae, 1971), producing large forces at the teeth. The
298 ventralmost fibres of temporalis running along the zygomatic process of the squamosal have a
299 largely horizontal direction of pull, and thus are likely to act as a strong retractor of the jaw.
300 Therefore, it appears that overall two largest masticatory muscles of the naked mole-rat provide it
301 with the ability to generate large bite forces, strong movements of the mandible in the antero-
302 posterior plane (propaliny) and potentially a wide gape. All these are highly useful characteristics
303 in a subterranean dwelling species that digs extensive tunnels with its incisors, as the naked mole-
304 rat does (Stein, 2000). Brett (1991) radio tracked individuals in a colony of 87 naked mole-rats
305 and found that the total length of tunnels was an impressive 3-4 km, corresponding to 3.6-4.5
306 tonnes of soil being excavated in a single year - the equivalent of 2.3-2.9  of new tunnels.
307 These are impressive statistics for a small rodent of average 34 g body mass. Such endeavours
308 impose high costs with respect to tooth wear, yet incisor growth is not dissimilar to that of other
309 rodents (Berkovitz & Faulkes, 2001), and perhaps offset as a limiting factor by the social
310 behaviour of the naked mole-rat, where digging activity is distributed among a large workforce
311 with strong jaws.

312 The iodine-enhanced microCT scans show very clearly that the zygomaticomandibularis muscle
313 does not pass through the infraorbital foramen and on to the rostrum in *Heterocephalus glaber*.
314 Thus, the naked mole-rat displays the protrogomorphous morphology (Wood, 1965), as do most

315 other genera in the Bathyergidae (Tullberg, 1899), although there is a very small extension of the
316 ZM through the infraorbital foramen in *Cryptomys* (Boller, 1970; Morlock, 1983) and *Fukomys*
317 (Van Daele *et al.*, 2009). In contrast, all other families in the Hystricognathi are hystricomorph
318 i.e. they possess a large infraorbital portion of the ZM that passes through an enlarged infraorbital
319 foramen and takes a wide origin on the rostrum. However, the 3D reconstructions demonstrate
320 that, although the naked mole-rat is technically protrogomorphous, it is very different in
321 morphology to the other extant protrogomorph, *Aplodontia rufa*. In the mountain beaver, the
322 origin of the ZM is restricted to the medial surface of the zygomatic arch and the internal surface
323 of the maxillary root of the zygoma (Druzinsky, 2010). It does not have the wide attachment at
324 the front of the orbit seen in *Heterocephalus glaber*. The morphology of the ZM in the naked
325 mole-rat very much resembles the hystricomorphous condition without the extension on to the
326 rostrum. Whether the naked mole-rat represents a protrogomorphous rodent that is in the process
327 of evolving hystricomorphy, or a hystricomorphous rodent that is secondarily losing the rostral
328 extension of the ZM is difficult to tell from the morphology alone. However, given the position of
329 the Bathyergidae within the rodent phylogeny (Fabre *et al.*, 2012), and the presence of
330 hystricomorphy in fossil genera (Lavocat, 1973) and ontogeny (Maier & Schrenk, 1987), it is
331 likely that the African mole-rats evolved from a hystricomorph ancestor. It appears that most of
332 the blesmols, *Heterocephalus* included, have undergone a shortening of the rostrum (Landry,
333 1957), which may account for the retreat of the ZM from the snout. The loss of the infraorbital
334 ZM may also have been an adaptation to increasing gape for incisor digging.

335 In conclusion, the naked mole-rat has evolved an enlarged set of masticatory muscles,
336 particularly the superficial masseter and temporalis. These large muscles enable the powerful bite
337 force and wide gape necessary for digging with the incisor teeth. The overall morphology is
338 protrogomorphous, but appears to have been evolved from a hystricomorphous ancestor, with the
339 infraorbital portion of the zygomaticomandibularis having been lost possibly through a rostral
340 shortening. The contrast-enhanced microCT technique has been shown to be a highly effective
341 tool for the visualisation of soft tissues, especially muscle. It is hoped that it will become part of
342 the standard toolkit of anatomical investigation in the future.

343 Acknowledgements

344 Many thanks are due to Professor Michael Fagan and Mrs Sue Taft (Department of Engineering,
345 University of Hull) for microCT scanning. The authors also very grateful to Dr Stephan
346 Lautenschlager (Department of Earth Sciences, University of Bristol) for creating the interactive
347 PDF.

348 References

- 349 **Allard MW, Honeycutt RL. 1992.** Nucleotide sequence variation in the mitochondrial 12S
350 rRNA gene and the phylogeny of African mole-rats (Rodentia: Bathyergidae). *Molecular*
351 *Biology and Evolution* **9**, 27-40.
- 352 **Ball SS, Roth VL. 1995.** Jaw muscles of new-world squirrels. *Journal of Morphology* **224**, 265-
353 291.
- 354 **Baverstock H, Jeffery NS, Cobb SN. 2013.** The morphology of the mouse masticatory
355 musculature. *Journal of Anatomy* **223**, 46-60.
- 356 **Blanga-Kanfi S, Miranda H, Penn O, Pupko T, DeBry RW, Huchon D. 2009.** Rodent
357 phylogeny revised: analysis of six nuclear genes from all major rodent clades. *BMC*
358 *Evolutionary Biology* **9**, 71.
- 359 **Boller N. 1970.** Untersuchungen an Schädel, Kaumuskulatur und äußerer Hirnform von
360 *Cryptomys hottentotus* (Rodentia, Bathyergidae). *Zeitschrift für wissenschaftliche*
361 *Zoologie* **181**, 7-65.
- 362 **Brandt JF. 1855.** Beiträge zur nähern Kenntniss der Säugethiere Russlands. *Mémoires de*
363 *l'Academie Imperiale des Sciences de St Pétersbourg, Sixième Série* **9**, 1-375.
- 364 **Brett RA 1991.** The ecology of naked mole-rat colonies: burrowing, food and limiting factors.
365 In: *The biology of the naked mole-rat*, eds P. W. Sherman, J. U. M. Jarvis and R. D.
366 Alexander, pp.137-184. Princeton University Press, New York.
- 367 **Berkovitz B, Faulkes, CG. 2001.** Eruption rates of the mandibular incisors of naked mole-rats
368 (*Heterocephalus glaber*). *Journal Of Zoology* **255**, 461–466.
- 369 **Buffenstein R. 2005.** The naked mole-rat: A new long-living model for human aging research.
370 *Journal of Gerontology* **60A**, 1369-1377.
- 371 **Byrd KE. 1981.** Mandibular movement and muscle activity during mastication in the guinea pig
372 (*Cavia porcellus*). *Journal of Morphology* **170**, 147-169.
- 373 **Cox PG, Jeffery N. 2011.** Reviewing the jaw-closing musculature in squirrels, rats and guinea
374 pigs with contrast-enhanced microCT. *Anatomical Record* **294**, 915-928.

- 375 **Druzinsky RE. 2010.** Functional anatomy of incisal biting in *Aplodontia rufa* and sciuriform
376 rodents – Part 1: Masticatory muscles, skull shape and digging. *Cells Tissues Organs* **191**,
377 510-522.
- 378 **Düring DN, Ziegler A, Thompson CK, Ziegler A, Faber C, Müller J, Scharff C, Elemans**
379 **CPH. 2013.** The songbird syrinx morphome: a three-dimensional high-resolution,
380 interactive morphological map of the zebra finch vocal organ. *BMC Biology* **11**, 1.
- 381 **Fabre P-H, Hautier L, Dimitrov D, Douzery EJP. 2012.** A glimpse on the pattern of rodent
382 diversification: a phylogenetic approach. *BMC Evolutionary Biology* **12**, 88.
- 383 **Faulkes CG, Verheyen E, Verheyen W, Jarvis JUM, Bennett NC. 2004.** Phylogeographical
384 patterns of genetic divergence and speciation in African mole-rats (Family :
385 Bathyergidae). *Molecular Ecology* **13**, 613-629.
- 386 **Faulkes CG, Bennett NC, Cotterill FPD, Stanley W, Mgone GF, Verheyen E. 2011.**
387 Phylogeography and cryptic diversity of the solitary-dwelling silvery mole-rat, genus
388 *Heliophobius* (family: Bathyergidae). *Journal Of Zoology* **285**, 324–338.
- 389 **Faulkes CG, Bennett NC. 2013.** Plasticity and constraints on social evolution in African mole-
390 rats: ultimate and proximate factors. *Philosophical Transactions of the Royal Society B*
391 **368**, 20120347.
- 392 **George ID, Holliday CM. 2013.** Trigeminal nerve morphology in *Alligator mississippiensis* and
393 its significance for crocodyliform facial sensation and evolution. *Anatomical Record* **296**,
394 670-680.
- 395 **Gignac PM, Kley NJ. 2014.** Iodine-enhanced microCT imaging: Methodological refinements for
396 the study of soft-tissue anatomy of post-embryonic vertebrates. *Journal of Experimental*
397 *Zoology Part B: Molecular and Developmental Evolution* **9999B**, 1-11.
- 398 **Gorniak GC. 1977.** Feeding in golden hamsters, *Mesocricetus auratus*. *Journal of Morphology*
399 **154**, 427-458.
- 400 **Greene EC. 1935.** Anatomy of the rat. *Transactions of the American Philosophical Society* **27**, 1-
401 370.
- 402 **Hautier L. 2010.** Masticatory muscle architecture in the gundi, *Ctenodactylus vali* (Mammalia:
403 Rodentia). *Mammalia* **74**, 153-162.
- 404 **Hautier L, Saksiri S. 2009.** Masticatory muscle architecture in the Laotian rock rat *Laonastes*
405 *aenigmamus* (Mammalia: Rodentia): new insights into the evolution of hystricognathy.
406 *Journal of Anatomy* **215**, 401-410.

- 407 **Hautier L, Lebrun R, Cox PG. 2012.** Patterns of covariation in the masticatory apparatus of
408 hystricognathous rodents: Implications for evolution and diversification. *Journal of*
409 *Morphology* **273**, 1319-1337.
- 410 **Hiimae K. 1971.** The structure and function of the jaw muscles in the rat (*Rattus norvegicus* L.)
411 III. The mechanics of the muscles. *Zoological Journal of the Linnean Society* **50**, 111-132.
- 412 **Honeycutt RL, Allard MW, Edwards SV, Schlitter DA. 1991.** Systematics and evolution of the
413 family Bathyergidae. In: Sherman PW, Jarvis JUM, Alexander RD, eds. *The Biology of*
414 *the Naked Mole-Rat*. Princeton: Princeton University Press, 45-65.
- 415 **Huchon D, Douzery EJP. 2001.** From the Old World to the New World : A molecular chronicle
416 of the phylogeny and biogeography of Hystricognath rodents. *Molecular Phylogenetics*
417 *and Evolution*. **20**, 238-251.
- 418 **Ingram CM, Burda H, Honeycutt RL. 2004.** Molecular phylogenetics and taxonomy of the
419 African mole-rats, genus *Cryptomys* and the new genus *Coetomys* Gray, 1864. *Molecular*
420 *Phylogenetics and Evolution* **31**, 997–1014.
- 421 **Jarvis JUM. 1981.** Eusociality in a mammal: Cooperative breeding in naked mole-rat colonies.
422 *Science* **212**, 571-573.
- 423 **Jarvis JUM. 1991.** Reproduction of naked mole-rats. In: Sherman PW, Jarvis JUM, Alexander
424 RD, eds. *The Biology of the Naked Mole-Rat*. Princeton: Princeton University Press, 384-
425 425.
- 426 **Jarvis JUM, Bennett NC. 1991.** Ecology and behaviour of the family Bathyergidae. In:
427 Sherman PW, Jarvis JUM, Alexander RD, eds. *The Biology of the Naked Mole-Rat*.
428 Princeton: Princeton University Press, 66-96.
- 429 **Jarvis JUM, Sherman PW. 2002.** *Heterocephalus glaber*. *Mammalian Species* **706**, 1-9.
- 430 **Jeffery NS, Stephenson R, Gallagher JA, Jarvis JC, Cox PG. 2011.** Micro-computed
431 tomography with iodine staining reveals the arrangement of muscle fibres. *Journal of*
432 *Biomechanics* **44**, 189-192.
- 433 **Kock D, Ingram CM, Frabotta LJ, Honeycutt RL, Burda H. 2006.** On the nomenclature of
434 Bathyergidae and *Fukomys* n. gen. (Mammalia: Rodentia). *Zootaxa* **1142**, 51-55.
- 435 **Landry SO. 1957.** The interrelationships of the New and Old World Rodents. *University of*
436 *California Publications in Zoology* **56**, 1-118.
- 437 **Lautenshlager S. 2014.** Palaeontology in the third dimension: a comprehensive guide for the
438 integration of three-dimensional content in publications. *Paläontologische Zeitschrift* **88**,
439 111-121.

- 440 **Lautenschlager S, Bright JA, Rayfield EJ. 2014.** Digital dissection – using contrast-enhanced
441 computed tomography scanning to elucidate hard- and soft-tissue anatomy in the
442 Common Buzzard *Buteo buteo*. *Journal of Anatomy* **224**, 412-431.
- 443 **Lavocat R. 1973.** Les rongeurs du Miocène de l’Afrique Orientale. I. Miocène Inférieur.
444 *Mémoires et Travaux de l’Institut de l’Ecole Pratique des Hautes Etudes, Montpellier* **1**,
445 1-284.
- 446 **Lavocat R. 1974.** What is an hystricomorph? In: Rowlands IW, Weir BJ, eds. *The Biology of*
447 *Hystricomorph Rodents*. London: Academic Press, 7-20.
- 448 **Luckett WP, Hartenberger J-L. 1985.** Evolutionary relationships among rodents: comments
449 and conclusions. In: Luckett WP, Hartenberger JL, eds. *Evolutionary Relationships*
450 *among Rodents: a Multidisciplinary Analysis*. New York: Plenum Press, 685-712.
- 451 **Maier W, Schrenk F. 1987.** The hystricomorphy of the Bathyergidae, as determined from
452 ontogenetic evidence. *Zeitschrift für Säugetierkunde* **52**, 156-164.
- 453 **Metscher BD. 2009.** MicroCT for comparative morphology: simple staining methods allow high-
454 contrast 3D imaging of diverse non-mineralized animal tissues. *BMC Physiology* **9**, 11.
- 455 **Morlok WF. 1983.** Vergleichend- und funktionell-anatomische Untersuchungen an Kopf, Hals
456 und Vorderextremität subterranean Nagetiere (Mammalia, Rodentia). *Courier*
457 *Forschungsinstitut Senckenberg* **64**, 1-237.
- 458 **Müller A. 1933.** Die Kaumusculatur des *Hydrochoerus capybara* und ihre Bedeutung für die
459 Formgestaltung des Schädels. *Morphologisches Jahrbuch* **72**, 1-59.
- 460 **Murphy RA, Beardsley AC. 1974.** Mechanical properties of the cat soleus muscle in situ.
461 *American Journal of Physiology* **227**, 1008-1013.
- 462 **Offermans M, De Vree F. 1989.** Morphology of the masticatory apparatus in the springhare,
463 *Pedetes capensis*. *Journal of Mammalogy* **70**, 701-711.
- 464 **Olivares AI, Verzi DH, Vassallo AI. 2004.** Masticatory morphological diversity and chewing
465 modes in South American caviomorph rodents (family Octodontidae). *Journal of Zoology*
466 **263**, 167-177.
- 467 **Rüppell E. 1842.** *Heterocephalus* nov. gen. Über Säugethiere aus der Ordnung der Nager (1834).
468 *Museum Senckenbergianum Abhandlungen* **3**, 91-116.
- 469 **Satoh K, Iwaku F. 2004.** Internal architecture, origin-insertion site, and mass of jaw muscles in
470 Old World hamsters. *Journal of Morphology* **267**, 987-999.
- 471 **Satoh K, Iwaku F. 2006.** Jaw muscle functional anatomy in Northern grasshopper mouse,
472 *Onychomys leucogaster*, a carnivorous murid. *Journal of Morphology* **267**, 987-999.

- 473 **Satoh K, Iwaku F. 2009.** Structure and direction of jaw adductor muscles as herbivorous
474 adaptations in *Neotoma mexicana* (Muridae, Rodentia). *Zoomorphology* **128**, 339-348.
- 475 **Schumacher GH, Rehmer H. 1962.** Über einige Unterschiede am Kauapparat bei Lagomorphen
476 und Rodentia. *Anatomischer Anzeiger* **111**, 103-122.
- 477 **Seluanov A, Hine C, Azpurua J, Feigenson M, Bozzella M, Mao Z, Catania KC, Gorbunova**
478 **V. 2009.** Hypersensitivity to contact inhibition provides a clue to cancer resistance of
479 naked mole-rat. *Proceedings of the National Academy of Science USA* **106**, 19352-19357.
- 480 **Smith ES, Omerbašić D, Lechner SG, Anirudhan G, Lapatsina L, Lewin GR. 2011.** The
481 molecular basis of acid insensitivity in the African naked mole-rat. *Science* **334**, 1557-
482 1560.
- 483 **Stein BR. 2000.** Morphology of subterranean rodents. In: Lacey EA, Patton JL, Cameron GN,
484 eds. *Life Underground: The Biology of Subterranean Rodents*. Chicago: University of
485 Chicago Press, 19-61.
- 486 **Thorington RW, Darrow K. 1996.** Jaw muscles of Old World squirrels. *Journal of Morphology*
487 **230**, 145-165.
- 488 **Tsai HP, Holliday CM. 2011.** Ontogeny of the *Alligator* cartilage traniliens and its significance
489 for sauropsid jaw muscle evolution. *PLoS ONE* **6**, e24935.
- 490 **Tucker R. 1981.** Digging behaviour and skin differentiations in *Heterocephalus glaber*. *Journal*
491 *of Morphology* **168**, 51-71.
- 492 **Tullberg, T. 1899.** Über das System der Nagethiere: eine phylogenetische Studie. *Nova Acta*
493 *Regiae Societatis Scientiarum Upsaliensis Series 3* **18**, 1-514.
- 494 **Turnbull WD. 1970.** Mammalian masticatory apparatus. *Fieldiana (Geology)* **18**, 147-356.
- 495 **Van Daele PAAG, Faullkes CG, Verheyen E, Adriaens D. 2007.** African mole-rats
496 (Bathyergidae): A complex radiation in tropical soils. In: Begall S, Burda H, Schleich CE
497 eds. *Subterranean Rodents: News from Underground*. Frankfurt: Springer, 357-373.
- 498 **Van Daele PAAG, Herrel A, Adriaens D. 2009.** Biting performance in teeth-digging African
499 mole-rats (*Fukomys*, Bathyergidae, Rodentia). *Physiological and Biochemical Zoology*
500 **82**, 40-50.
- 501 **Vickerton P, Jarvis J, Jeffery N. 2013.** Concentration-dependent specimen shrinkage in iodine-
502 enhanced microCT. *Journal of Anatomy* **223**, 185-193.
- 503 **Weijjs WA. 1973.** Morphology of muscles of mastication in the Albino Rat, *Rattus norvegicus*
504 (Berkenhout, 1769). *Acta Morphologica Neerlandico-Scandinavica* **11**, 321-340.

- 505 **Weijs WA, Dantuma R. 1975.** Electromyography and mechanics of mastication in the albino rat.
506 *Journal of Morphology* **146**, 1-34.
- 507 **Wilson DE, Reeder DM. 2005.** *Mammal Species of the World*. Baltimore: Johns Hopkins Press.
- 508 **Wood AE. 1965.** Grades and clades among rodents. *Evolution* **19**, 115-130.
- 509 **Wood AE. 1974.** The evolution of the Old World and New World hystricomorphs. In: Rowlands
510 IW, Weir BJ, eds. *The Biology of Hystricomorph Rodents*. London: Academic Press, 21-
511 60.
- 512 **Wood AE. 1985.** The relationships, origin and dispersal of the hystricognathous rodents. In:
513 Luckett WP, Hartenberger JL, eds. *Evolutionary Relationships among Rodents: a*
514 *Multidisciplinary Analysis*. New York: Plenum Press, 475-513.
- 515 **Woods CA. 1972.** Comparative myology of jaw, hyoid, and pectoral appendicular regions of
516 New and Old World hystricomorph rodents. *Bulletin of the American Museum of Natural*
517 *History* **147**, 115-198.
- 518 **Woods CA, Hermanson JW. 1985.** Myology of hystricognath rodents: an analysis of form,
519 function and phylogeny. In: Luckett WP, Hartenberger JL, eds. *Evolutionary*
520 *Relationships among Rodents: a Multidisciplinary Analysis*. New York: Plenum Press,
521 685-712.
- 522 **Woods CA, Howland EB. 1979.** Adaptive radiation of capromyid rodents: anatomy of the
523 masticatory apparatus. *Journal of Mammalogy* **60**, 95-116.

Table 1 (on next page)

Masses and relative proportions of masticatory muscles of *Heterocephalus glaber*

Muscle	Mass (g)	Percentage
Superficial masseter	0.057	23.4
Deep masseter	0.062	25.5
Anterior ZM	0.007	2.9
Posterior ZM	0.006	2.6
Infraorbital ZM	0.005	5.4
Temporalis	0.078	32.2
Medial pterygoid	0.015	6.1
Lateral pterygoid	0.013	2.0
Total	0.242	100.0

Figure 1

Masticatory muscles of *Heterocephalus glaber*.

Right lateral view of a 3D reconstruction of the cranium, mandible and masticatory muscles of *Heterocephalus glaber*. Abbreviations: iozm, infraorbital zygomaticomandibularis; dm, deep masseter, sm superficial masseter; t, temporalis. Scale bar = 5mm.

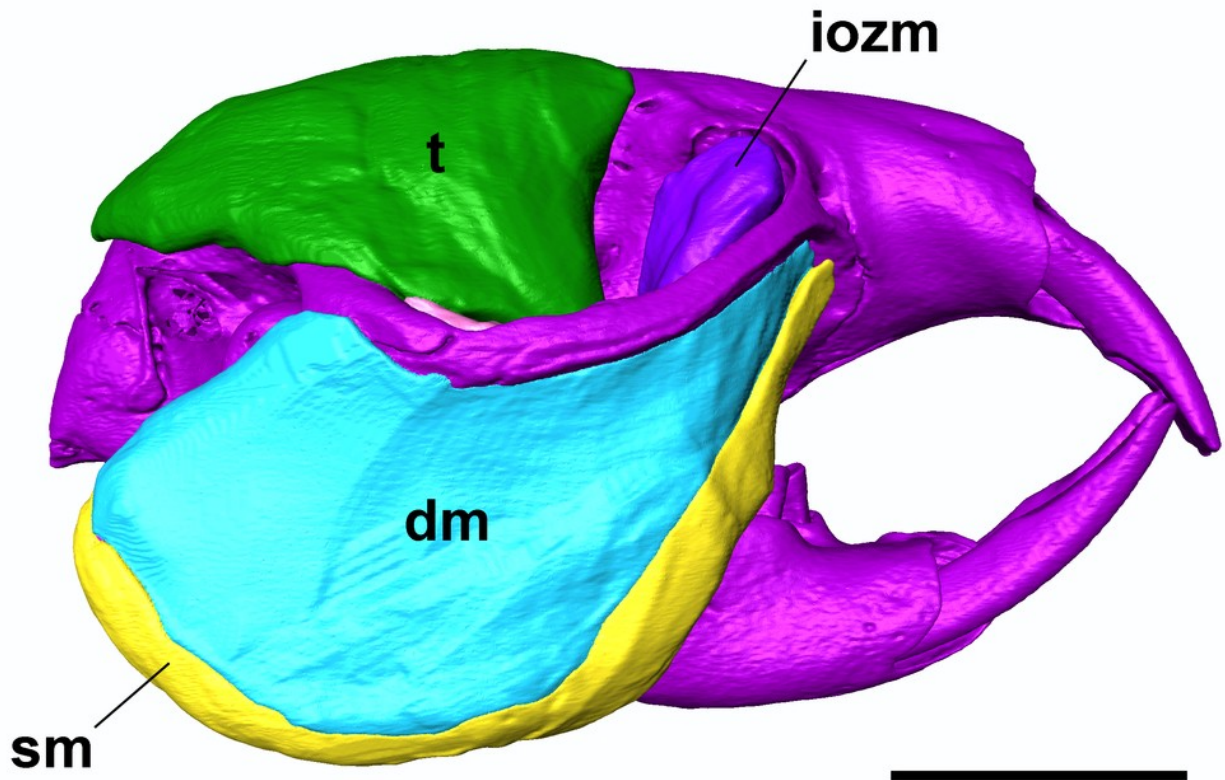

Figure 2

Iodine-enhanced microCT scan of *Heterocephalus glaber*

Coronal microCT slice through the head of *Heterocephalus glaber*. Abbreviations: d, digastric (not reconstructed); dm, deep masseter; lp, lateral pterygoid; m, mandible; mp, medial pterygoid; pr, pars reflexa of the superficial masseter; sm, superficial masseter; t, temporalis. White line on 3D reconstruction shows position of slice. Scale bar = 5mm.

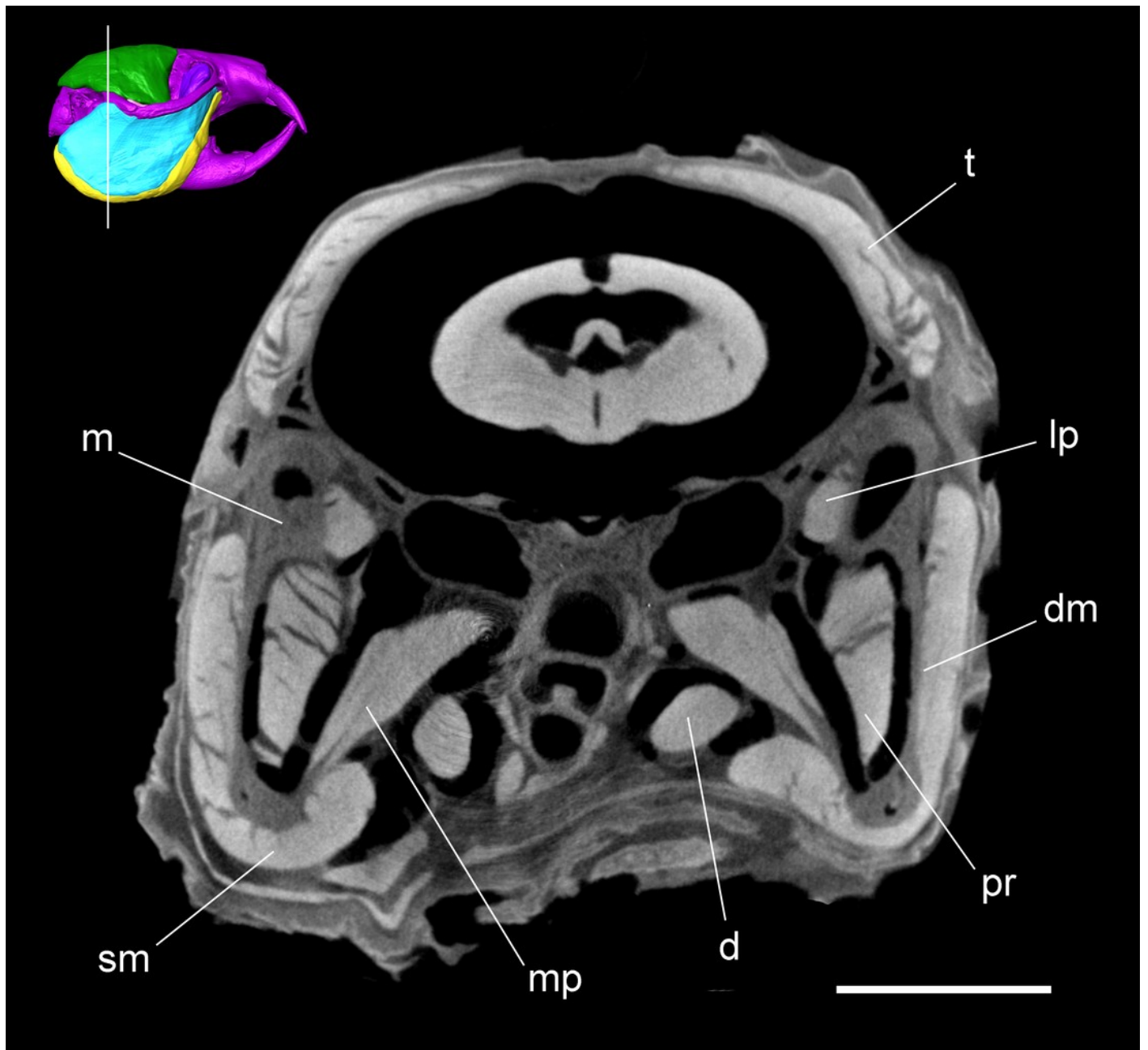

Figure 3

Superficial masseter and pterygoid muscles of *Heterocephalus glaber*

Right lateral view of a 3D reconstruction of the cranium, mandible, superficial masseter and pterygoid muscles of *Heterocephalus glaber*. Cranium and mandible transparent for visualisation of muscles attaching to medial mandibular surface. Abbreviations: lp, lateral pterygoid; mp, medial pterygoid; sm, superficial masseter. Scale bar = 5mm.

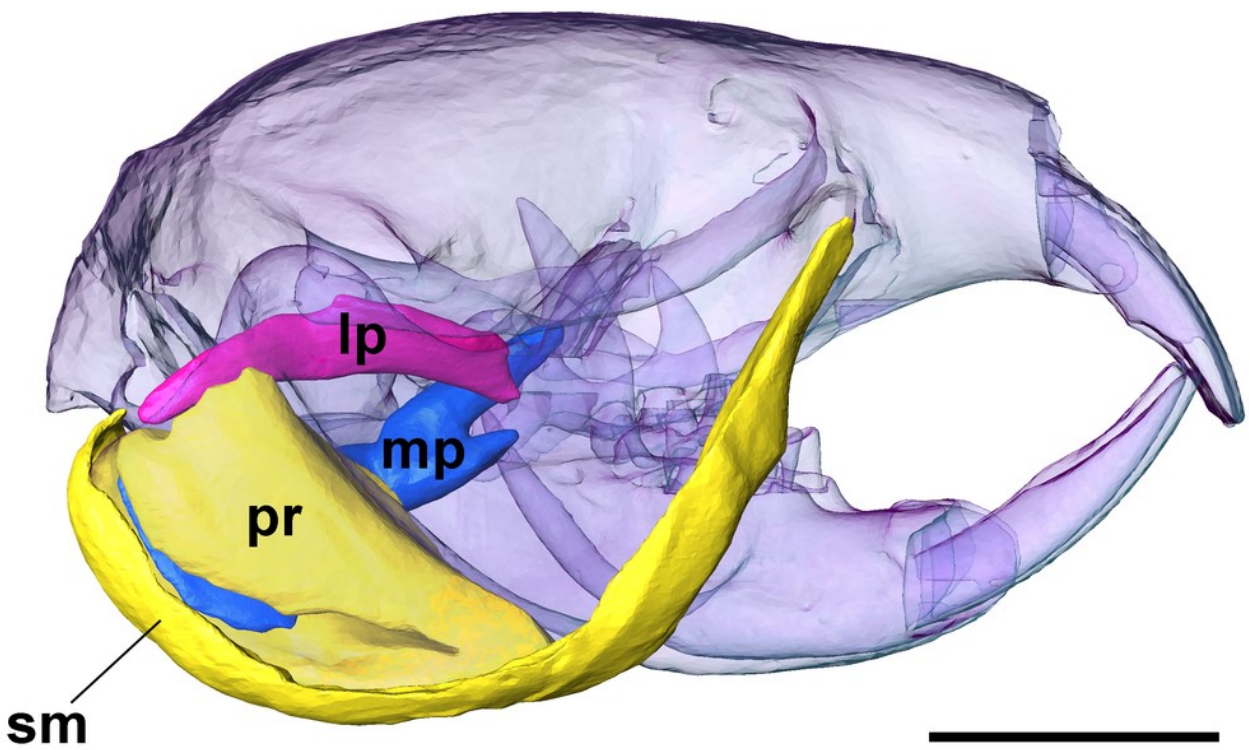

Figure 4

Iodine-enhanced microCT scan of *Heterocephalus glaber*

Transverse microCT slice through the head of *Heterocephalus glaber*. Abbreviations: azm, anterior zygomaticomandibularis; dm, deep masseter; mp, medial pterygoid; pr, pars reflexa of the superficial masseter; pzm, posterior zygomaticomandibularis; sm, superficial masseter. White line on 3D reconstruction shows position of slice. Scale bar = 5mm.

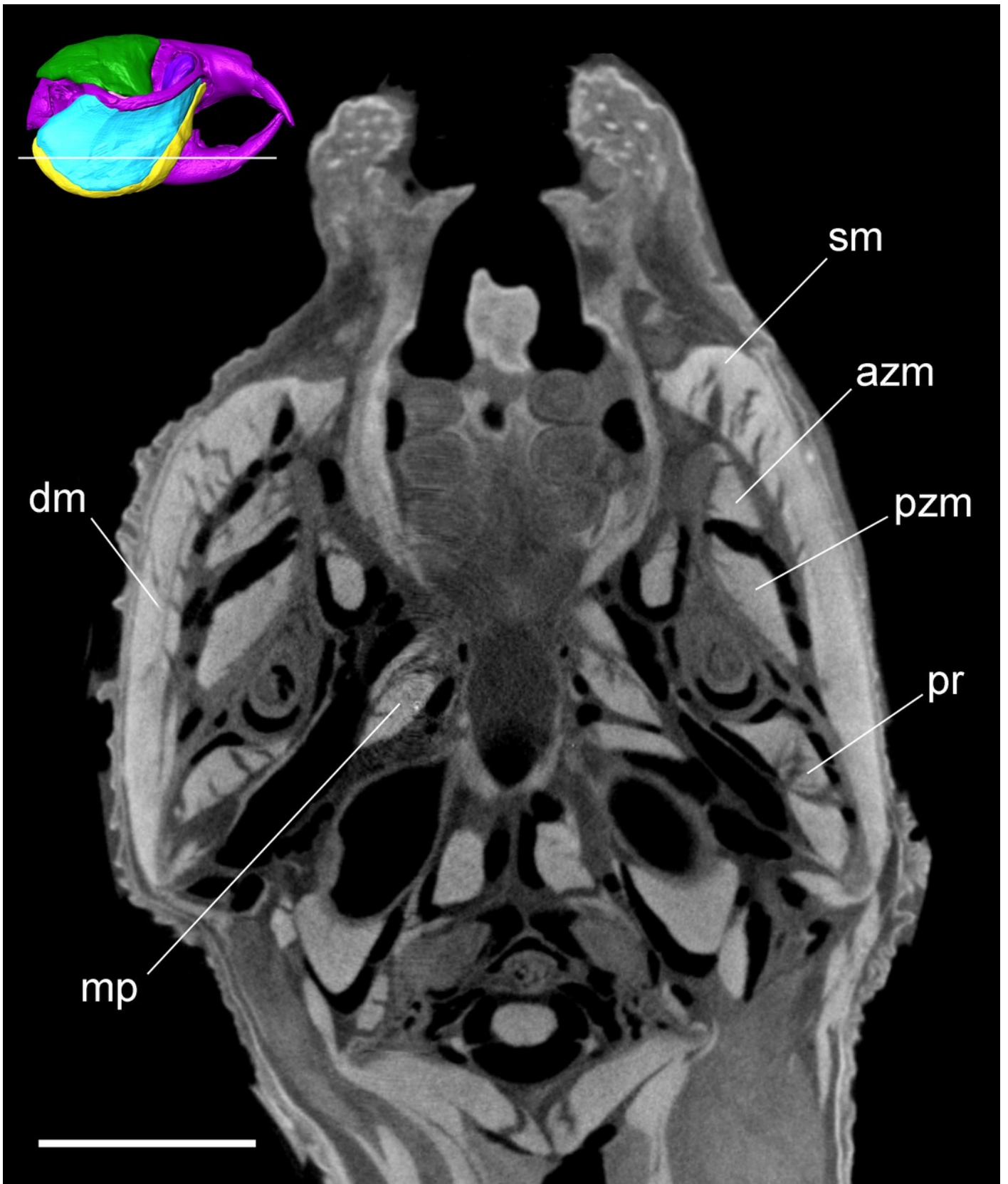

Figure 5

Temporalis and zygomaticomandibularis muscles of *Heterocephalus glaber*

Right lateral view of a 3D reconstruction of the cranium, mandible, temporalis and zygomaticomandibularis muscles of *Heterocephalus glaber*. Abbreviations: azm, anterior zygomaticomandibularis; iozm, infraorbital zygomaticomandibularis; pzm, posterior zygomaticomandibularis; t, temporalis. Scale bar = 5mm.

