# Peer

## Phenotype characteristics of gastric epithelial mucus in patients with different gastric diseases: from superficial gastritis to gastric cancer

Nannan Dong<sup>1,2,3</sup>, Rui Guo<sup>1,2,3</sup>, Yuehua Gong<sup>1,2,3</sup> and Yuan Yuan<sup>1,2,3</sup>

<sup>2</sup> The First Hospital of China Medical University, Tumor Etiology and Screening Department of Cancer Institute and General Surgery, Shenyang, LiaoNing, China

<sup>3</sup> The First Hospital of China Medical University, Key Laboratory of Cancer Etiology and Prevention in Liaoning Education Department, Shenyang, LiaoNing, China

## ABSTRACT

**Background**. Gastric gland mucin is important for maintaining the basic function of the gastric mucosa, protecting it from foreign substances and reducing the occurrence of gastric diseases. Exploring the phenotype of gastric gland mucus changes during the progression of gastric disease is of great clinical significance.

Methods. A total of 483 patients with different gastric diseases were collected in this study, including 82 superficial gastritis (SG), 81 atrophic gastritis (AG), 168 dysplasia (GD), and 152 gastric cancer (GC). Mucin staining was performed using HID-ABpH2.5-PAS method and was further grouped according to the mucin coloration. **Results.** The phenotypic characteristics of mucin during disease progression were divided into neutral, acidic, and mucus-free types. Furthermore, acidic mucus can be divided into type I, type II, and type III. The SG group was dominated by neutral mucus (100%), and the AG was dominated by acid mucus (81.48%), which gradually increased with the severity of atrophy (P < 0.05). The GD and GC groups were dominated by mucus-free (43.45%, 78.29%), and as the degree of GD worsened, neutral and acidic mucus gradually decreased and mucus-free increased (P < 0.001). From the SG, AG, GD, and GC progression, neutral and acidic mucus gradually decreased, and mucusfree gradually increased. Acidic mucin revealed that type III (red-brown black) mucin was predominant in AG, GD, and GC, and increased with the degree of AG, GD, as well as the biological behavior of GC. In the lesion adjacent to high-grade GD or GC, type III acid mucin is predominant.

**Conclusion**. There were three mucin phenotypes in the process of gastric diseases. With the disease progression, the trend of phenotypic change was that neutral and acidic mucus gradually decreased and mucus-free increased. The appearance of type III mucin suggested a relatively serious phase of gastric diseases and may be a more suitable candidate for follow-up monitoring of patients with GC risk.

**Subjects** Gastroenterology and Hepatology, Pathology, Histology **Keywords** Gastric mucus, Gastric disease, HID-ABpH2.5-PAS

Submitted 17 August 2020 Accepted 2 January 2021 Published 25 February 2021

Corresponding authors Yuehua Gong, yhgong@cmu.edu.cn Yuan Yuan, yuanyuan@cmu.edu.cn

Academic editor Maria Cristina Albertini

Additional Information and Declarations can be found on page 12

DOI 10.7717/peerj.10822

Copyright 2021 Dong et al.

Distributed under Creative Commons CC-BY 4.0

OPEN ACCESS

<sup>&</sup>lt;sup>1</sup> The First Hospital of China Medical University, Key Laboratory of GI Cancer Etiology and Prevention in Liaoning Province, Shenyang, LiaoNing, China

#### INTRODUCTION

Mucins, a family of large and heavily glycosylated proteins, represent the main component of this hydrophilic gel-like mixture, and act as key molecules in the maintenance of gastrointestinal homeostasis (Duarte et al., 2016; Jin et al., 2017) and protect the gastric mucosa from the damage from external environment (Ota & Katsuyama, 1992; Amieva & El-Omar, 2008). These mucins are divided into two subtypes: surface mucin and gland mucin (De Bolos, Garrido & Real, 1995; Teixeira et al., 2002). The former is secreted from the surface cells of the gastric mucosa, while the latter is located in the lower layer of the gastric mucosa from the gland mucous cells. The stomach wall covered with surface mucus will not be directly exposed to the gastric juice environment with strong acid and proteases. Under normal circumstances, surface mucin can reduce gastric mucosal irritation caused by food friction, resist pepsin damage to gastric mucosa and reduce H<sup>+</sup> penetration to maintain the mucus-bicarbonate barrier function (Jin et al., 2017). Surface mucus is also important in drugs absorption process, namely for those that are gastric pH-sensitive (Virili et al., 2019). Gastric gland mucins are derived from pyloric glands, mucus neck cells, and fundus gland cells (*Robbe et al., 2004*). These mucus are important for maintaining the basic function of the gastric mucosa, protecting against foreign substances, and reducing the occurrence of gastric diseases (Nakayama, 2014).

The occurrence of GC is due to the chronic inflammation of the gastric mucosa under the long-term effect of pathogenic factors, which can further cause AG, IM (intestinal metaplasia), GD and GC (Oue et al., 2019) following the Correa's Model. Exploring the changes of mucus phenotype during the above pathological process is of great significance to reveal the occurrence and development of gastric diseases. It has been reported that expression and glycosylation of mucins are associated with gastric carcinogenesis including invasion, proliferation and regulation of tumor cells (Hollingsworth & Swanson, 2004; Andrianifahanana, Moniaux & Batra, 2006; Betge et al., 2016; Pinho & Reis, 2015). Several studies have suggested that the type of mucin expressed in early and advanced gastric carcinomas is of clinical significance, alluding to biologic differences in precursor lesions and/or pathways of malignant transformation (Ha Kim et al., 2006; Kim et al., 2013; Koseki et al., 2000; Yamazaki et al., 2006). Accumulating evidence has indicated that different mucin phenotypes of GC have distinct clinical characteristics and exhibit specific genetic and epigenetic changes (*Oue et al., 2015*). Thus, mucin phenotype classification is useful to understand GC pathogenesis. However, it is not exactly clear how the phenotype of gastric gland mucus changes during the progression of gastric disease.

In this study, we used AB-PAS mucus staining method to explore the changes of mucus phenotype during the occurrence and development of gastric diseases, which would provide clues and help to reveal the occurrence and development of gastric diseases (*Oue et al., 2019*).

## **MATERIALS AND METHODS**

#### The subjects

A total of 483 patients with different gastric diseases were included in this study, among them 283 patients underwent gastroscopic biopsy and 118 patients underwent endoscopic submucosal dissection (ESD) surgery at the Endoscopy Center of the First Affiliated Hospital of China Medical University from July 2014 to March 2018. In addition, 82 cases from the on-site GC screening project in Zhuanghe county, Liaoning province from January 2014 to December 2014. They were diagnosed as 82 SG, 81 AG, 168 GD, 152 GC, including 299 males and 184 females, with an average age of 60.25 years old. The *H. pylori* infection was detected using ASSURE *Hp* rapid test (MP Diagnostics<sup>TM</sup>). The histopathological diagnostic criteria of the subjects referred to the updated Sydney classification system. This study was approved by the Ethics Committee of the First Affiliated Hospital of China Medical University, and the subjects signed informed consents ([2013]135 and 2016[161]).

#### HID-ABpH2.5-PAS mucin histochemical staining

The specific steps of HID-ABpH2.5 PAS mucin histochemical staining followed the instructions of the kit (kit was purchased from Beijing Regen Biotechnology Co., Ltd.). In short, after dewaxing to water, the slides were placed in the solution (A1:A2 = 50:3), away from light for 18–24 h at 24 °C–28 °C. After that, stained with Alcian blue for 20 min, and next incubated with periodic acid for 30 s, and then schiff reagent was added for 2 min, and at last the slides were acidified, dehydrated and mounted. Neutral mucus material is red, acidic mucus material is blue, mixed mucus material is blue-purple or purple-blue, and the nucleus is brown.

#### The phenotypes of different acid mucus

In acid mucus, sialic acid mucus is blue, and sulfuric acid mucus is brownish black. Further, according to the different coloration of acid mucin, the gastric mucosa is divided into type I (blue or brown-black), type II (red-blue) and type III (red-brown black). If there is more than one mucus phenotype in the lesion, the most important mucus phenotype is classified.

#### **Statistical analysis**

SPSS 16.0 software was used for statistical analysis. P < 0.05 was statistically significant. The descriptive statistics of continuous variables are mean, standard deviation, minimum and maximum, while categorical variables are count and percentage. Chi-square test or Fisher's exact test were used to determine the statistical association between categorical variables, and t test was used to determine the statistical association between continuous variables.

## RESULTS

#### The baseline characteristics of the subjects

A total of 82 SG, 81 AG, 168 GD, and 152 GC were included in this study, the average age and gender composition of each group were shown in Table 1, of which the SG group was younger compared with other groups, with statistical significance (P = 0.000). In terms

Table 1 Baseline c	haracteristics of 4	83 subjects.			
Characteristcs	SG	AG	GD	GC	P value
Total cases	82	81	168	152	
Age (years)	52.09	61.46	61.73	62.39	0.000
Sex (%)					
Male	42 (51.22)	46 (56.79)	112 (66.67)	99 (65.13)	0.067
Female	40 (48.78)	35 (43.21)	56 (33.33)	53 (34.87)	

of male and female composition, the difference between the groups was not statistically significant (P = 0.067).

#### Mucous phenotype characteristics of different gastric diseases

We compared the mucin staining of mucosal tissues in different gastric diseases, as shown in Table 2 and Fig. 1. Of the total 483 patients, 135 (27.89%), 154 (31.82%), and 195 (40.29%) were neutral, acidic mucus, and mucus-free respectively. Among them, 100% of the SG group was neutral mucus. The patients with AG were mainly acid mucus, accounting for 81.48%, followed by neutral mucus accounting for 14.81%, and the difference between the groups was statistically significant (P = 0.000). The patients with GD were mainly without mucus (43.45%), followed by acidic mucus (35.12%) and neutral mucus (21.43%), the difference between the groups was statistically significant (P = 0.000). The patient (P = 0.000); patients with GC were similar to patients with GD, and mainly stained without mucus (78.29%), the rest were neutral mucus (2.63%) and acid mucus (19.08%). The difference between the groups was statistically significant (P = 0.000).

In the comparison between different disease groups, the expression of neutral mucus gradually decreased from SG, AG to GD and GC, with a positivity of 100%, 14.81%, 21.43% and 2.63%, respectively, and the difference between the groups was statistically significant (P = 0.000). The expression of acidic mucus gradually decreased (81.48%, 35.12% and 19.08%) respectively, the difference between the groups was statistically significant (P = 0.000). Those mucus-free expression gradually increased (3.71%, 43.45% and 78.29%) respectively, the difference between the groups was statistically significant (P = 0.000). It can be seen that SG was mainly composed of neutral mucus, AG was mainly expressed by acidic mucus, and GD and GC tissues were mainly expressed by mucus-free. With the progress of gastric disease, neutral and acidic mucus expression gradually decreased, and those without mucus expression gradually increased.

## Subgroup analysis of mucous phenotype characteristics of different gastric diseases

Further, we analyzed mucin staining in different subgroups of AG, GD, and GC. The results were shown in Table 3. In AG, there was no statistically significant difference in the percentage of neutral mucus and acid mucus in the antrum, corpus and angle of stomach (P = 0.874). In mild atrophy, neutral and acid mucus accounted for 33.33 and 53.33%, respectively. The acid mucus of moderate and severe AG were 85.11% and 94.74%, respectively, higher than that of mild AG, and the difference between the groups

Table 2         Mucous phenotype characteristics of different gastric diseases.							
Diseases	Cases	Neutral mucus (%)	Acidic mucus (%)	Non-mucus (%)	P value		
Total	483	135 (27.89)	154 (31.82)	195 (40.29)			
SG	82	82 (100)	0	0	0.000		
AG	81	12 (14.81)	66 (81.48)	3 (3.71)	0.000		
GD	168	36 (21.43)	59 (35.12)	73 (43.45)	0.000		
GC	152	4 (2.63)	29 (19.08)	119 (78.29)	0.000		
P value		0.000	0.000	0.000			

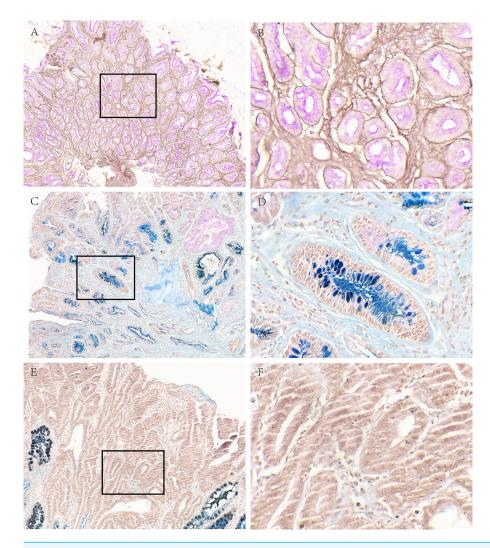

**Figure 1** Mucous phenotype characteristics of different gastric diseases. (A, B) Representative picture of neutral mucus (red) in the SG group. (C, D) Representative picture of acid mucus (blue) in the AG group. (E, F) Representative picture of mucus-free in GC group. A, C and E were made at ×100 magnification; B, D and F were magnified images (×400) of the boxed sections depicted at left.

Full-size DOI: 10.7717/peerj.10822/fig-1

Diseases	Cases	Neutral mucus (%)	Acidic mucus (%)	Non-mucus (%)	P value
AG	81	12 (14.81)	66 (81.48)	3 (3.71)	
Position					
Corpus	15	2 (13.33)	13 (86.67)	0 (0)	
Angle	13	2 (15.38)	10 (76.92)	1 (7.69)	0.874
Antrum	53	8 (15.09)	43 (81.13)	2 (3.78)	
Degree					
Mild	15	5 (33.33)	8 (53.33)	2 (13.34)	
Moderate	47	6 (12.77)	40 (85.11)	1 (2.12)	0.020
Severe	19	1 (5.26)	18 (94.74)		
GD	168	36 (21.43)	59 (35.12)	73 (43.45)	
Low-grade	96	33 (34.38)	48 (50.00)	15 (15.62)	0.000
High-grade	72	3 (4.17)	11 (15.28)	58 (80.56)	0.000
GC	152	4 (2.63)	29 (19.08)	119 (78.29)	
Intestinal type	78	4 (5.13)	12 (15.38)	62 (79.49)	
Diffuse type	46	0 (0)	11 (23.91)	35 (76.09)	0.500
Mixed type	3	0 (0)	1 (33.33)	2 (66.67)	0.500
Unclassifiable	25	0 (0)	5 (20.00)	20 (80.00)	

Table 3 Subgroup analysis of mucous phenotype characteristics of different gastric diseases.

was statistically significant (P = 0.02). In the low-grade of GD, neutral, acidic mucus, mucus-free were 34.38%, 50.00%, 15.62%, and in the high-grade were 4.17%, 15.28%, 80.56%, the difference between the groups was statistically significant (P = 0.000). In GC, mucus-free was the highest in intestinal-type, followed by diffuse-type, unclassifiable type and mixed-type, but the difference was not statistically significant (P = 0.5). It can be seen that in AG, acid mucus gradually increases with the severity of gastric disease, in GD, as the degree increasing, neutral and acid mucus gradually decreased, and no mucus increased. Among various histological types of GC, those with no mucus were the highest.

## The analysis of mucous phenotype characteristics of different *H. pylori* status

Among the AG, GD, and GC samples included in this study, there were 151 patients with *H. pylori* infection information. We compared the relationship of *H. pylori* infection status and different mucus phenotypes in the overall disease group and among the three disease groups, respectively. As shown in Table 4, the results indicated that in the overall disease group, there was no difference in mucus phenotype between the *H. pylori* positive and negative groups (P = 0.724). However in AG subgroup, the *H. pylori* positive group was mainly acidic mucus type (72.97%), and the *H. pylori* negative group was mainly neutral mucus (100%). There was no difference in mucus phenotype between *H. pylori* positive and negative groups in GD, GC subgroups (P = 0.879, 0.819).

#### The distribution of acidic mucus phenotype in different diseases

We further conducted a comparative analysis of acidic mucus phenotypes among different gastric diseases, including AG, GD and GC, as shown in Table 5 and Fig. 2. The results

Diseases	Нр	Cases	Neutral mucus (%)	Acidic mucus (%)	Mucus-free (%)	P value
Total	Positive	97	15 (15.46)	41 (42.27)	41 (42.27)	0.724
l otal	Negative	53	7 (13.21)	20 (37.73)	26 (49.06)	0.724
AG	Positive	37	8 (21.62)	27 (72.97)	2 (5.41)	0.000
AG	Negative	8	8 (100)	0 (0)	0 (0)	0.000
GD	Positive	33	6 (18.18)	10 (30.30)	17 (51.52)	0.879
GD	Negative	26	6 (23.08)	8 (30.77)	12 (46.15)	0.079
GC	Positive	27	1 (3.71)	4 (14.81)	22 (81.48)	0.819
GC	Negative	19	1 (5.26)	4 (21.05)	14 (73.69)	0.019

 Table 4
 Subgroup analysis of mucous phenotype characteristics of different H. pylori status.

Table 5 The distribution of acidic mucus phenotype in different disease	Table 5	The distribution of acidic mucus	s phenotype in different diseases
---	---------	----------------------------------	-----------------------------------

Diseases	Cases	Type I (%)	Type II (%)	Type III (%)	P value
CAG	66	11 (16.67)	10 (15.15)	45 (68.18)	0.000
Position					
Corpus	13	0 (0)	2 (15.38)	11 (84.62)	
Angle	10	1 (10)	2 (20)	7 (70)	0.348
Antrum	43	10 (23.26)	6 (13.95)	27 (62.79)	
Degree					
Mild	8	3 (37.5)	1 (12.5)	4 (50)	
Moderate	40	5 (12.5)	7 (17.5)	28 (70)	0.505
Severe	18	3 (16.67)	2 (11.11)	13 (72.22)	
GD	59	3 (5.08)	12 (20.34)	44 (74.58)	0.000
Low-grade	48	3 (6.25)	12 (25)	33 (68.75)	0.014
High-grade	11	0 (0)	0 (0)	11(100)	0.014
GC	29	2 (6.90)	6 (20.69)	21 (72.41)	0.000
Intestinal type	12	0 (0)	3 (25)	9 (75)	
Diffuse type	11	0 (0)	2 (18.18)	9 (81.82)	0.091
Mixed type	1	0 (100)	0 (0)	1 (100)	0.091
Unclassifiable	5	2 (40)	1 (20)	2 (40)	

showed that the acidic mucus phenotype can be further subdivided into three subtypes: type I, sialic acid or mucin sulfate; type II, neutral and acidic sialic acid mucin, occasionally, mucin sulfate, or both; type III, neutral and sulfuric acid mucus mainly, occasionally, sialic acid mucin, or both.

Among 66 cases of AG, there was 11 cases of type I (16.67%), 10 cases of type II (15.15%) and 45 cases of type III (68.18%); in 59 cases of GD, there was 3 cases of type I (5.08), 12 cases of type II (20.34%) and 44 cases of type III (74.58%); in terms of 29 cases of GC, there were 2 cases of type I (6.9%), 6 cases of type II (20.69%) and 21 cases of type III (72.41%).

Further stratified according to location and degree in AG, there was no statistically significant difference in mucin subtype (P = 0.348, P = 0.505). In the 59 cases of GD, including 48 cases of low-grade and 11 cases of high-grade, type III were the mainly

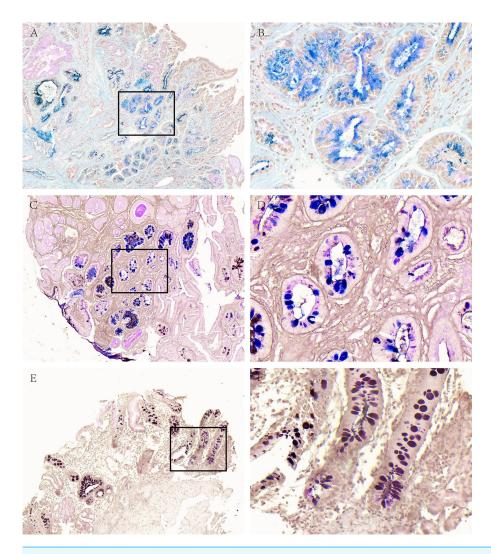

**Figure 2** Acidic mucus phenotype in AG. (A, B) Representative picture of type I (blue). (C, D) Representative picture of type II (red-blue). (E, F) Representative picture of type III (red-brown black). A, C and E were made at ×100 magnification; B, D and F were magnified images (×400) of the boxed sections depicted in A, C and E.

Full-size DOI: 10.7717/peerj.10822/fig-2

subtype, especially with 100% in the high-grade (P = 0.000). There were 12 cases of intestinal-type GC and 11 cases of diffuse-type GC with mucin subtype, all of which were mainly type III, and the difference between the groups was not statistically significant (P = 0.091).

## The comparation of acid mucus phenotypes in the lesion adjacent to high-grade GD or GC

There were 112 cases of IM nearby the above-mentioned high-grade GD and GC. In order to further analyze the correlation between different mucus phenotypes and high-grade GD or GC. As shown in Table 6 and Fig. 3, in high-grade GD, intestinal and diffuse GC, type

Table 6         The comparation of acid mucus phenotypes in the lesion adjacent to high-grade GD or GC.						
GD/GC	Cases	<b>Type I (%)</b>	Type II (%)	Type III (%)	P value	
High-grade	42	4 (9.53)	3 (7.14)	35 (83.33)	0.000	
Intestinal type	49	4 (8.16)	1 (2.04)	44 (89.8)		
Diffuse type	13	1 (7.69)	0 (0)	12 (92.31)	0.980	
Mixed type	2	0 (0)	0	2 (100)	0.980	
Unclassifiable	6	1 (16.67)	0	5 (83.33)		

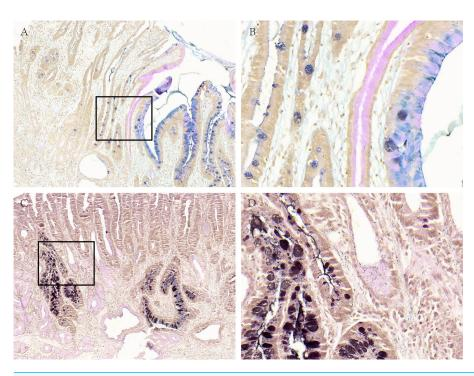

Figure 3 Acid mucus phenotypes in the lesion adjacent to GC. (A, B) Acid mucus of type II can be seen in the lesion adjacent to GC. (C, D) Acid mucus of type III can be seen in the lesion adjacent to GC. A and C were made at ×100 magnification; B and D were magnified images (×400) of the boxed sections depicted in A and C.

Full-size DOI: 10.7717/peerj.10822/fig-3

III acid mucin is predominant, without statistically significant difference between groups (P = 0.714).

## DISCUSSION

Current research findings suggest that mucin subtypes and clinical relevance are reported differently in the literature, but most of the data always support that different mucin subtypes are associated with the risk of intestinal gastric adenocarcinoma (Ha Kim et al., 2006; Kim et al., 2013; Koseki et al., 2000; Yamazaki et al., 2006). That is to say, the progression of gastric precancerous lesions to GC is a slow and gradual development process, at least targeted monitoring can be performed by mucin typing, and there is an opportunity to detect and remove tumorous lesions early. Although there are currently no clinically deterministic predictive biomarkers in clinical use, the use of mucin staining for subtype analysis can further stratify people who are already at risk (*Hondo et al., 2017*). In this study, we explored the changes of different mucus phenotypes during the progression of gastric disease.

Usually, the gastric epithelium, pyloric gland, and duodenal gland mainly secrete neutral mucus (*Linden et al., 2008*). The goblet cells and intestinal glands of the small and large intestine mucosa mainly secrete acidic mucus (*Reis et al., 1999*). Under normal physiological conditions, the staining of gastric mucin showed red neutral mucin, but in some pathological conditions, such as IM, carcinogenesis, etc., the characteristics of gastric mucin staining can change with the specific state. Kazuhiro Yamanoi et al. reported that the reduction of gastric mucus is related to the high mitotic activity of tumor cells, which represents an increase in malignant potential (*Yamanoi & Nakayama, 2018*). The results of our study showed that in the SG, neutral mucus was dominant, but in AG with IM, acid mucus was mainly expressed, which produced by intestinal metaplasia glands. In the GD and GC, it was mainly expressed as mucus-free phenotype. During the progression of gastric diseases from SG, AG, GD, and GC, the expression of neutral and acidic mucus gradually decreased, mucus-free expression gradually increased. From this we can speculate that the disappearance of epithelial mucus phenotype may be one of the high-risk factors for the progression of gastric disease.

*H. pylori* persistent infection of the normal gastric mucosa triggers a chronic inflammatory process designated by chronic gastritis. The presence of virulent *H. pylori* strains together with host immune vulnerability can lead to severe mucosal atrophy with focal loss of gland architecture and disease progression (*Correa & Houghton, 2007*). In fact, the development of IM originates multiple foci where superficial foveolar cells with neutral mucin expression are gradually replaced by acidic producing cells with an intestinal phenotype (*Correa, 1992*). In our study, we found in AG subgroup, the *H. pylori* positive group was mainly acidic mucus type and the *H. pylori* negative group was mainly neutral mucus. There was no difference in mucus phenotype between *H. pylori* positive and negative groups in GD, GC subgroups. It was the truth that with the progress of IM, the colonization of *H. pylori* gradually decreased, especially in the stage of GC, there was basically no colonization (*Chen et al., 2019*), so AG was dominant with acid mucus in *H. pylori* positive.

The main feature of intestinal epithelium is acid mucin staining while once IM occurs in the gastric mucosa, acidic mucin can be shown in gastric epithelium. Acid mucin can be divided into sialic acid or sulfated mucin, which can be used to evaluate two types using combined HID-AB staining, and the latter is brown stained with ferric diamine (HID). *Filipe et al.* (1994) used this method to distinguish mucin phenotypes: type I expressed only salivary mucin, type II expressed a hybrid form of a mixture of gastric mucosa and intestinal mucin, and type III expressed neutral and sulfated mucin. It is still not clear whether there is a chronological relationship between the expression of these three types of mucins (*Reis et al.*, 1999; *Silva et al.*, 2002; *Gutierrez-Gonzalez & Wright*, 2008). During the initial development of gastric diseases with IM, the neutral mucin in normal mucosa gradually decreased, while salivary mucin appeared and became the main type of mucin. In the serious stages of IM, sulfate mucin appeared and may become the main ingredient. In this study, we detected acid mucin in AG, GD, and GC, and found that type III mucin was the main type in the three types of lesions, and increased with the change of the IM degree, the GD grade and the biological behavior of GC. In lesion next to high-grade GD, intestinal-type and diffuse GC, the type III acidic mucin is predominant. The emergence of type III mucin is a progressive stage of IM, which can become the best candidate for follow-up monitoring of patients with GC risk. In addition, based on a meta-analysis of 7 studies, including patients with GIM in 2014 and no accompanying dysplasia (929 patients with type II or III mucin, and 1112 patients with type I mucin), these patients ranged from 3-12.8 years of GC developed during the follow-up period. Compared with individuals of type I, the risk of GC was 3.33 times higher (95% confidence interval, 1.96–5.64) (Altayar et al., 2020; Gawron et al., 2020). Consistent with the AGA (American Gastroenterological Association) guideline (Banks et al., 2019), the recent ESGE (European Society of Gastrointestinal Endoscopy) guideline also mentioned that mucin staining has prognostic value, which is contrary to the 2012 ESGE guideline that opposes GIM subtype guidance for prognosis (Dinis-Ribeiro et al., 2012; Pimentel-Nunes et al., 2019). Considering the potential prognostic value and the opportunity to generate stronger clinical and epidemiological evidence, as well as the pathologist's minimum cost and effort, recommendations for routine typing of mucin are advisable.

From a histochemical point of view, the pH value of normal gastric mucin is neutral, and they are dyed red with periodate-Schiff (PAS). Chronic AG is histologically characterized by chronic inflammation of the gastric mucosa, with decreasing number of gastric gland cells and increasing intestinal metaplastic glands, therefore acid mucin replaces the original gastric mucin and gets blue stained with pH 2.5 Alcian blue. Therefore, AB-PAS combined staining can distinguish normal epithelium with IM. Recently, the expression profile of different mucins has been analyzed with antibodies. MUC5AC, MUC6, MUC2, and CD10 have been found to be specifically expressed in the gastric foveolar epithelium, pyloric gland cells, goblet cells, and brush border, respectively (*Kim et al., 2013*). However, this antibody staining method cannot further distinguish GI mixed type mucin into salivary mucin and sulfated mucin, that is, it cannot distinguish between type II and type III. Moreover, compared with antibody staining, the HID-AB-PAS method is more time-saving, efficient, and cheaper and cost-effective.

However, the current study was limited that although we have seen the dynamic changes of gastric mucus phenotype during the progression of gastric disease, whether the disappearance of mucus phenotype is "cause" or "effect", the conclusions are not consistent, and further study is needed in the future such as functional assays with relevant study models (cell lines, mice...). Although we found that *H. pylori* positive and negative groups have different dominant mucus phenotype, however, in AG, GD, GC subgroups, the difference was not obvious. And due to the limitation of the number of cases, we did not further analyze the acidic mucus subtypes between *H. pylori* status, which has yet to be further studied.

In summary, this study explored the phenotype of gastric gland mucus changes during the progression of gastric disease and found that the disappearance of mucus phenotype is one of the high-risk factors for the progression of gastric diseases. The appearance of type III mucin is a relatively serious phase of gastric diseases and may be a more suitable candidate for follow-up monitoring of patients with GC risk. In China, there is currently still no effective method for clinical management and prognosis follow-up of patients with IM and dysplasia. With the continuous improvement of our understanding of mucin typing, the expansion of research samples and the increasing awareness of clinicians, we will get more evidence to support, continue to improve our clinical management of GIM and dysplasia patients, and ultimately improve the early detection rate of GC and reduce its mortality.

## **ADDITIONAL INFORMATION AND DECLARATIONS**

### Funding

This work was supported by the National Natural Science Foundation of Liaoning Province (2019-MS-388). The funders had no role in study design, data collection and analysis, decision to publish, or preparation of the manuscript.

## **Grant Disclosures**

The following grant information was disclosed by the authors: National Natural Science Foundation of Liaoning Province: 2019-MS-388.

### **Competing Interests**

The authors declare there are no competing interests.

#### **Author Contributions**

- Nannan Dong performed the experiments, prepared figures and/or tables, authored or reviewed drafts of the paper, and approved the final draft.
- Rui Guo analyzed the data, prepared figures and/or tables, and approved the final draft.
- Yuehua Gong conceived and designed the experiments, analyzed the data, prepared figures and/or tables, authored or reviewed drafts of the paper, and approved the final draft.
- Yuan Yuan conceived and designed the experiments, analyzed the data, authored or reviewed drafts of the paper, and approved the final draft.

## **Human Ethics**

The following information was supplied relating to ethical approvals (i.e., approving body and any reference numbers):

Our study was approved by the Ethics Committee of the First Affiliated Hospital of China Medical University (approval number: [2013]135) and (ethics numbers 2016[161]).

#### **Data Availability**

The following information was supplied regarding data availability:

Raw data, including mucous phenotype characteristics of different gastric diseases and acidic mucus phenotype in CAG and in the lesion next to GC, are available as Supplemental File.

#### **Supplemental Information**

Supplemental information for this article can be found online at http://dx.doi.org/10.7717/ peerj.10822#supplemental-information.

## REFERENCES

- Altayar O, Davitkov P, Shah SC, Gawron AJ, Morgan DR, Turner K, Mustafa RA. 2020. AGA technical review on gastric intestinal metaplasia-epidemiology and risk factors. *Gastroenterology* **158(3)**:732–744 e716 DOI 10.1053/j.gastro.2019.12.002.
- Amieva MR, El-Omar EM. 2008. Host-bacterial interactions in Helicobacter pylori infection. *Gastroenterology* 134(1):306–323 DOI 10.1053/j.gastro.2007.11.009.
- Andrianifahanana M, Moniaux N, Batra SK. 2006. Regulation of mucin expression: mechanistic aspects and implications for cancer and inflammatory diseases. *Biochimica et Biophysica Acta/General Subjects* 1765(2):189–222.
- Banks M, Graham D, Jansen M, Gotoda T, Coda S, Di Pietro M, Uedo N, Bhandari P,
   Pritchard DM, Kuipers EJ, Rodriguez-Justo M, Novelli MR, Ragunath K, Shepherd
   N, Dinis-Ribeiro M. 2019. British Society of Gastroenterology guidelines on the
   diagnosis and management of patients at risk of gastric adenocarcinoma. *Gut* 68(9):1545–1575 DOI 10.1136/gutjnl-2018-318126.
- Betge J, Schneider NI, Harbaum L, Pollheimer MJ, Lindtner RA, Kornprat P, Ebert MP, Langner C. 2016. MUC1, MUC2, MUC5AC, and MUC6 in colorectal cancer: expression profiles and clinical significance. *Virchows Archiv* 469(3):255–265 DOI 10.1007/s00428-016-1970-5.
- Chen XH, Wang A, Chu AN, Gong YH, Yuan Y. 2019. Mucosa-associated microbiota in gastric cancer tissues compared with non-cancer tissues. *Frontiers in Microbiology* 10:1261 DOI 10.3389/fmicb.2019.01261.
- **Correa P. 1992.** Human gastric carcinogenesis: a multistep and multifactorial process– first American cancer society award lecture on cancer epidemiology and prevention. *Cancer Research* **52(24)**:6735–6740.
- Correa P, Houghton J. 2007. Carcinogenesis of *Helicobacter pylori*. *Gastroenterology* 133(2):659–672 DOI 10.1053/j.gastro.2007.06.026.
- **De Bolos C, Garrido M, Real FX. 1995.** MUC6 apomucin shows a distinct normal tissue distribution that correlates with Lewis antigen expression in the human stomach. *Gastroenterology* **109(3)**:723–734 DOI 10.1016/0016-5085(95)90379-8.
- Dinis-Ribeiro M, Areia M, Vries AC, Marcos-Pinto R, Monteiro-Soares M, O'Connor A, Pereira C, Pimentel-Nunes P, Correia R, Ensari A, Dumonceau JM, Machado JC, Macedo G, Malfertheiner P, Matysiak-Budnik T, Megraud F, Miki K, O'Morain C, Peek RM, Ponchon T, Ristimaki A, Rembacken B, Carneiro F, Kuipers EJ, European Society of Gastrointestinal E, European Helicobacter Study G, European Society of P, Sociedade Portuguesa de Endoscopia D. 2012. Management of precancerous conditions and lesions in the stomach (MAPS): guideline from the European

Society of Gastrointestinal Endoscopy (ESGE), European Helicobacter Study Group (EHSG), European Society of Pathology (ESP), and the Sociedade Portuguesa de Endoscopia Digestiva (SPED). *Endoscopy* **44**(1):74–94 DOI 10.1055/s-0031-1291491.

- Duarte HO, Freitas D, Gomes C, Gomes J, Magalhaes A, Reis CA. 2016. Mucin-Type O-Glycosylation in gastric carcinogenesis. *Biomolecules* 6(3):33 DOI 10.3390/biom6030033.
- Filipe MI, Munoz N, Matko I, Kato I, Pompe-Kirn V, Jutersek A, Teuchmann S, Benz M, Prijon T. 1994. Intestinal metaplasia types and the risk of gastric cancer: a cohort study in Slovenia. *International Journal of Cancer* 57(3):324–329 DOI 10.1002/ijc.2910570306.
- Gawron AJ, Shah SC, Altayar O, Davitkov P, Morgan D, Turner K, Mustafa RA. 2020. AGA technical review on gastric intestinal metaplasia-natural history and clinical outcomes. *Gastroenterology* **158**(3):705–731 e705 DOI 10.1053/j.gastro.2019.12.001.
- **Gutierrez-Gonzalez L, Wright NA. 2008.** Biology of intestinal metaplasia in 2008: more than a simple phenotypic alteration. *Digestive and Liver Disease* **40**(7):510–522 DOI 10.1016/j.dld.2008.02.029.
- Ha Kim G, Am Song G, Youn Park D, Han Lee S, Hyun Lee D, Oh Kim T, Jae Jo H, Heo J, Hwan Kang D, Cho M. 2006. CDX2 expression is increased in gastric cancers with less invasiveness and intestinal mucin phenotype. *Scandinavian Journal of Gastroenterology* 41(8):880–886 DOI 10.1080/00365520500497140.
- Hollingsworth MA, Swanson BJ. 2004. Mucins in cancer: protection and control of the cell surface. *Nature Reviews Cancer* 4(1):45–60 DOI 10.1038/nrc1251.
- Hondo FY, Kishi H, Safatle-Ribeiro AV, Pessorrusso FCS, Ribeiro U, Maluf-Filho F.
  2017. Characterization of the mucin phenotype can predict gastric cancer recurrence after endoscopic mucosal resection. *Arquivos de Gastroenterologia* 54(4):308–314
  DOI 10.1590/s0004-2803.201700000-38.
- Jin C, Kenny DT, Skoog EC, Padra M, Adamczyk B, Vitizeva V, Thorell A, Venkatakrishnan V, Linden SK, Karlsson NG. 2017. Structural diversity of human gastric mucin glycans. *Molecular & Cellular Proteomics* 16(5):743–758 DOI 10.1074/mcp.M117.067983.
- Kim DH, Shin N, Kim GH, Song GA, Jeon TY, Kim DH, Lauwers GY, Park DY. 2013. Mucin expression in gastric cancer: reappraisal of its clinicopathologic and prognostic significance. *Archives of Pathology and Laboratory Medicine* **137(8)**:1047–1053 DOI 10.5858/arpa.2012-0193-OA.
- Koseki K, Takizawa T, Koike M, Ito M, Nihei Z, Sugihara K. 2000. Distinction of differentiated type early gastric carcinoma with gastric type mucin expression. *Cancer* 89(4):724–732

DOI 10.1002/1097-0142(20000815)89:4<724::AID-CNCR2>3.0.CO;2-4.

Linden SK, Sutton P, Karlsson NG, Korolik V, McGuckin MA. 2008. Mucins in the mucosal barrier to infection. *Mucosal Immunol* 1(3):183–197 DOI 10.1038/mi.2008.5.

- Nakayama J. 2014. Dual roles of gastric gland mucin-specific O-glycans in prevention of gastric cancer. *Acta Histochemica et Cytochemica* 47(1):1–9 DOI 10.1267/ahc.13034.
- Ota H, Katsuyama T. 1992. Alternating laminated array of two types of mucin in the human gastric surface mucous layer. *Histochemical Journal* 24(2):86–92 DOI 10.1007/BF01082444.
- Oue N, Sentani K, Sakamoto N, Uraoka N, Yasui W. 2019. Molecular carcinogenesis of gastric cancer: Lauren classification, mucin phenotype expression, and cancer stem cells. *International Journal of Clinical Oncology* 24(7):771–778 DOI 10.1007/s10147-019-01443-9.
- **Oue N, Sentani K, Sakamoto N, Yasui W. 2015.** Clinicopathologic and molecular characteristics of gastric cancer showing gastric and intestinal mucin phenotype. *Cancer Science* **106(8)**:951–958 DOI 10.1111/cas.12706.
- Pimentel-Nunes P, Libanio D, Marcos-Pinto R, Areia M, Leja M, Esposito G, Garrido M, Kikuste I, Megraud F, Matysiak-Budnik T, Annibale B, Dumonceau JM, Barros R, Flejou JF, Carneiro F, Van Hooft JE, Kuipers EJ, Dinis-Ribeiro M. 2019. Management of epithelial precancerous conditions and lesions in the stomach (MAPS II): European Society of Gastrointestinal Endoscopy (ESGE), European Helicobacter and Microbiota Study Group (EHMSG), European Society of Pathology (ESP), and Sociedade Portuguesa de Endoscopia Digestiva (SPED) guideline update 2019. *Endoscopy* 51(4):365–388 DOI 10.1055/a-0859-1883.
- Pinho SS, Reis CA. 2015. Glycosylation in cancer: mechanisms and clinical implications. *Nature Reviews Cancer* 15(9):540–555 DOI 10.1038/nrc3982.
- Reis CA, David L, Correa P, Carneiro F, Bolos Cde, Garcia E, Mandel U, Clausen H, Sobrinho-Simoes M. 1999. Intestinal metaplasia of human stomach displays distinct patterns of mucin (MUC1, MUC2, MUC5AC, and MUC6) expression. *Cancer Research* 59(5):1003–1007.
- Robbe C, Capon C, Coddeville B, Michalski JC. 2004. Structural diversity and specific distribution of O-glycans in normal human mucins along the intestinal tract. *Biochemical Journal* 384(Pt 2):307–316 DOI 10.1042/BJ20040605.
- Silva E, Teixeira A, David L, Carneiro F, Reis CA, Sobrinho-Simoes J, Serpa J, Veerman E, Bolscher J, Sobrinho-Simoes M. 2002. Mucins as key molecules for the classification of intestinal metaplasia of the stomach. *Virchows Archiv* 440(3):311–317 DOI 10.1007/s004280100531.
- Teixeira A, David L, Reis CA, Costa J, Sobrinho-Simoes M. 2002. Expression of mucins (MUC1, MUC2, MUC5AC, and MUC6) and type 1 Lewis antigens in cases with and without Helicobacter pylori colonization in metaplastic glands of the human stomach. *The Journal of Pathology* **197**(1):37–43 DOI 10.1002/path.1083.
- Virili C, Antonelli A, Santaguida MG, Benvenga S, Centanni M. 2019. Gastrointestinal malabsorption of thyroxine. *Endocrine Reviews* 40(1):118–136 DOI 10.1210/er.2018-00168.

- Yamanoi K, Nakayama J. 2018. Reduced alphaGlcNAc glycosylation on gastric gland mucin is a biomarker of malignant potential for gastric cancer, Barrett's adenocarcinoma, and pancreatic cancer. *Histochemistry and Cell Biology* 149(6):569–575 DOI 10.1007/s00418-018-1667-8.
- Yamazaki K, Tajima Y, Makino R, Nishino N, Aoki S, Kato M, Sakamoto M, Morohara K, Kaetsu T, Kusano M. 2006. Tumor differentiation phenotype in gastric differentiated-type tumors and its relation to tumor invasion and genetic alterations. *World Journal of Gastroenterology* 12(24):3803–3809 DOI 10.3748/wjg.v12.i24.3803.